

Федеральное государственное автономное образовательное учреждение высшего образования
Первый Московский государственный медицинский университет имени И.М. Сеченова
Министерства здравоохранения Российской Федерации (Сеченовский Университет)

Кафедра анатомии человека

АНАТОМИЯ СПИННОМОЗГОВЫХ НЕРВОВ

презентация для студентов специальности:
Медико-профилактическое дело

Составление: Стрижков А.Е.

Постоянный адрес в сети: http://strizhkov.com/education/documents/nn_spin.pdf

Москва - 2021

Образование СМН

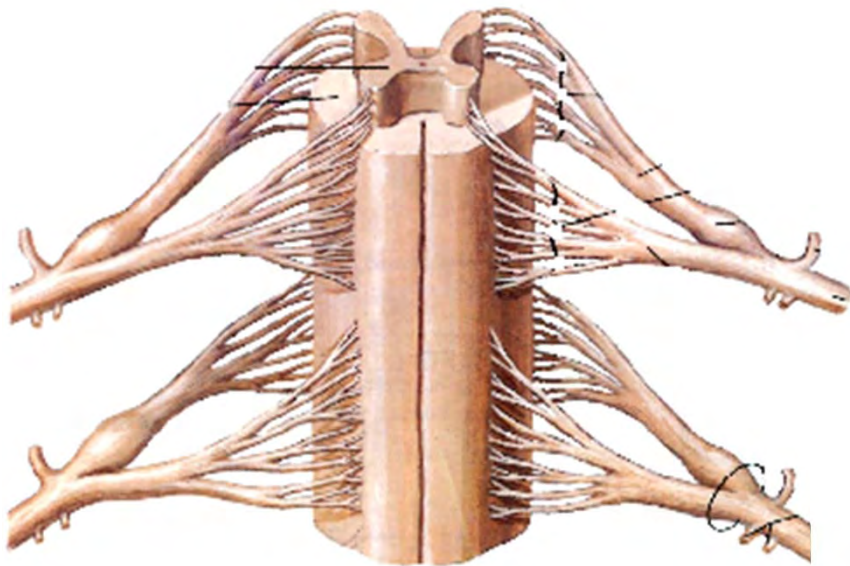

Место слияния корешков
СМН:

- До узла – 5%
- После узла – 12-15%
- На уровне узла – 80%



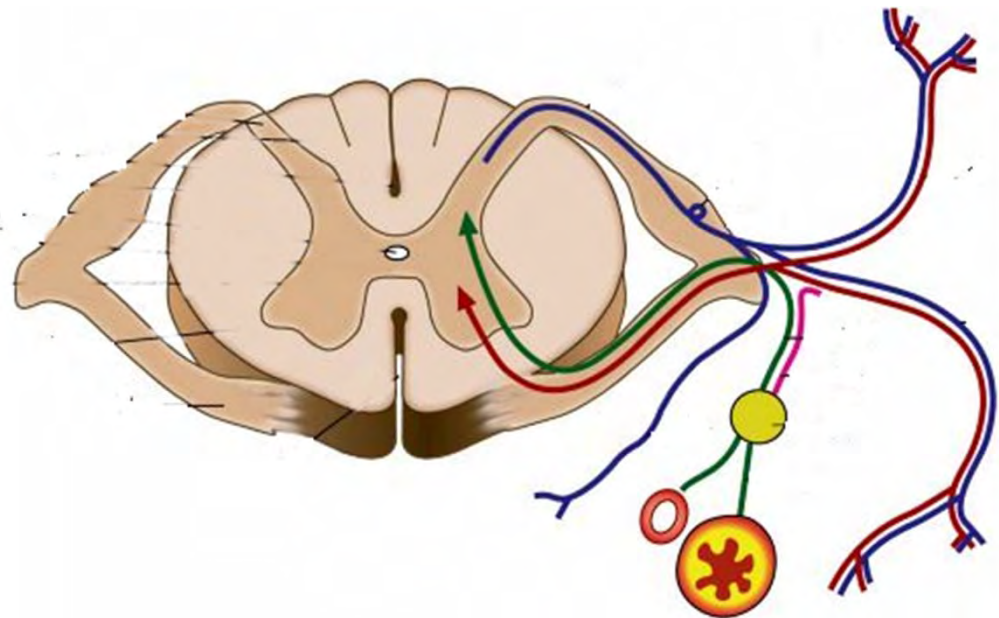

Ветви спинномозговых нервов



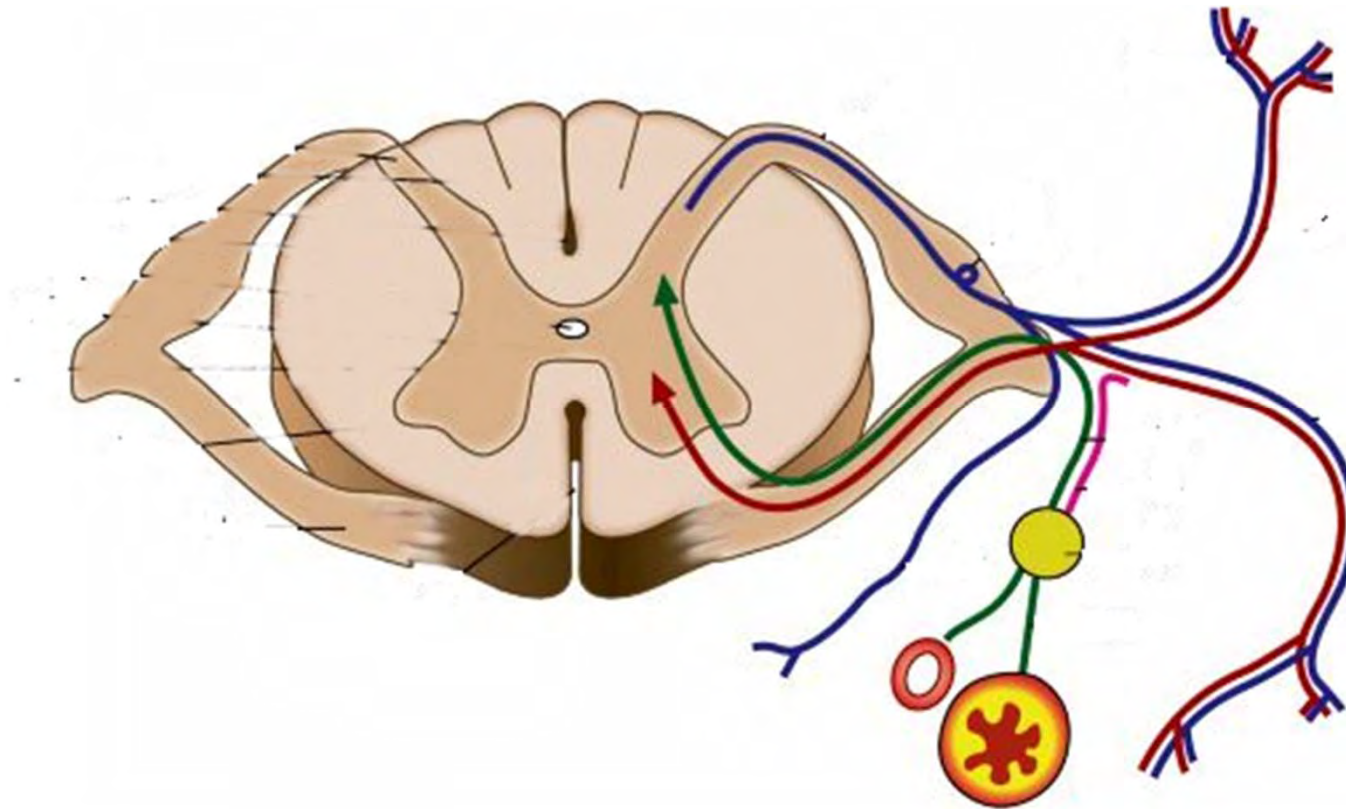

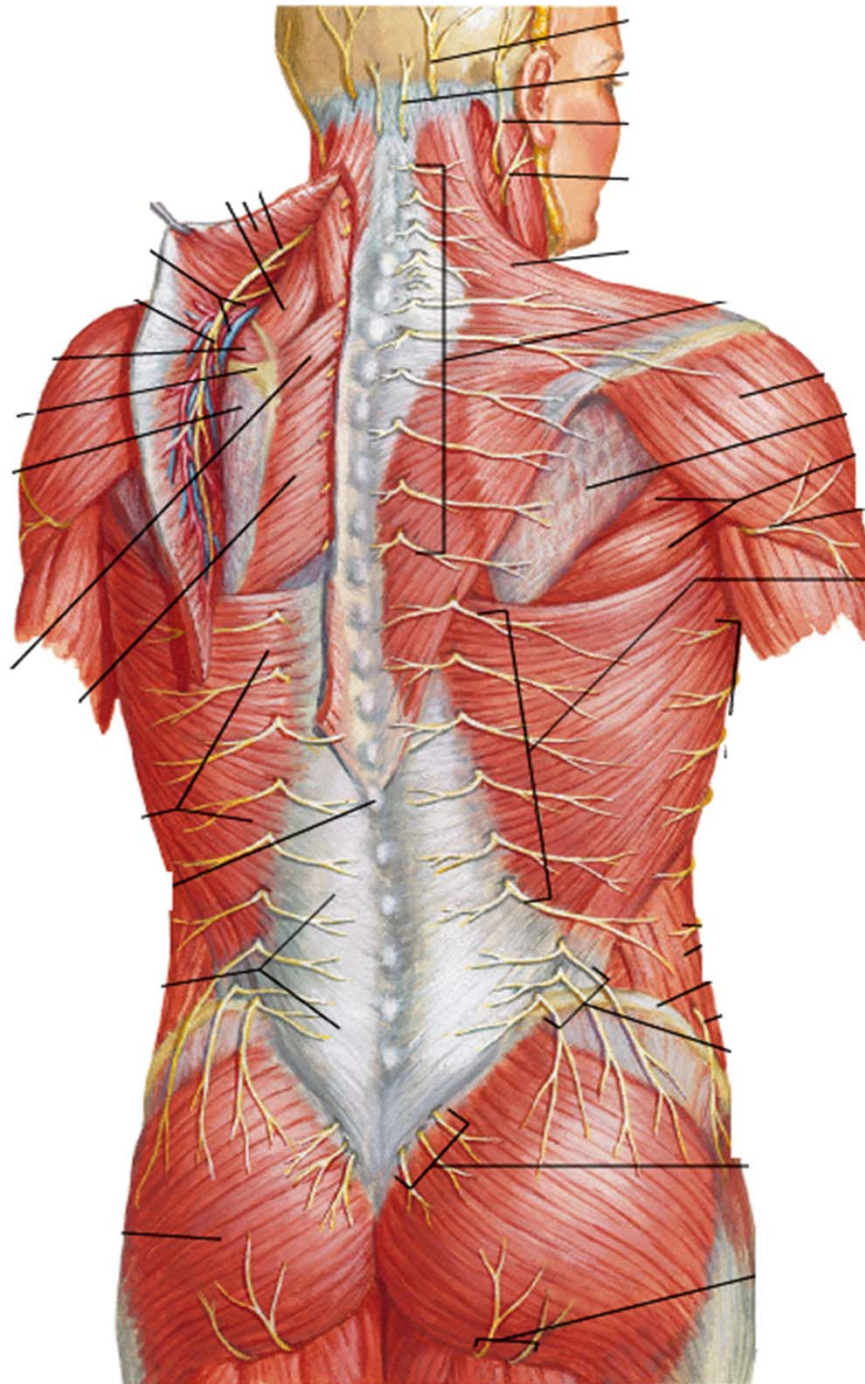

Задние ветви
СМН

Передние ветви грудных СМН

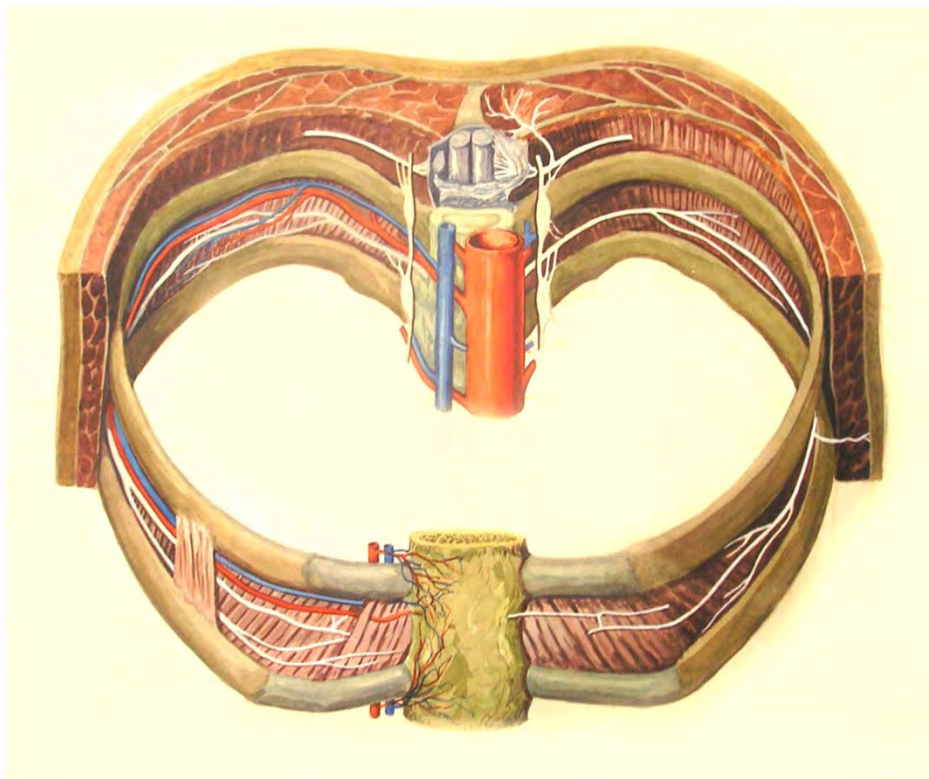

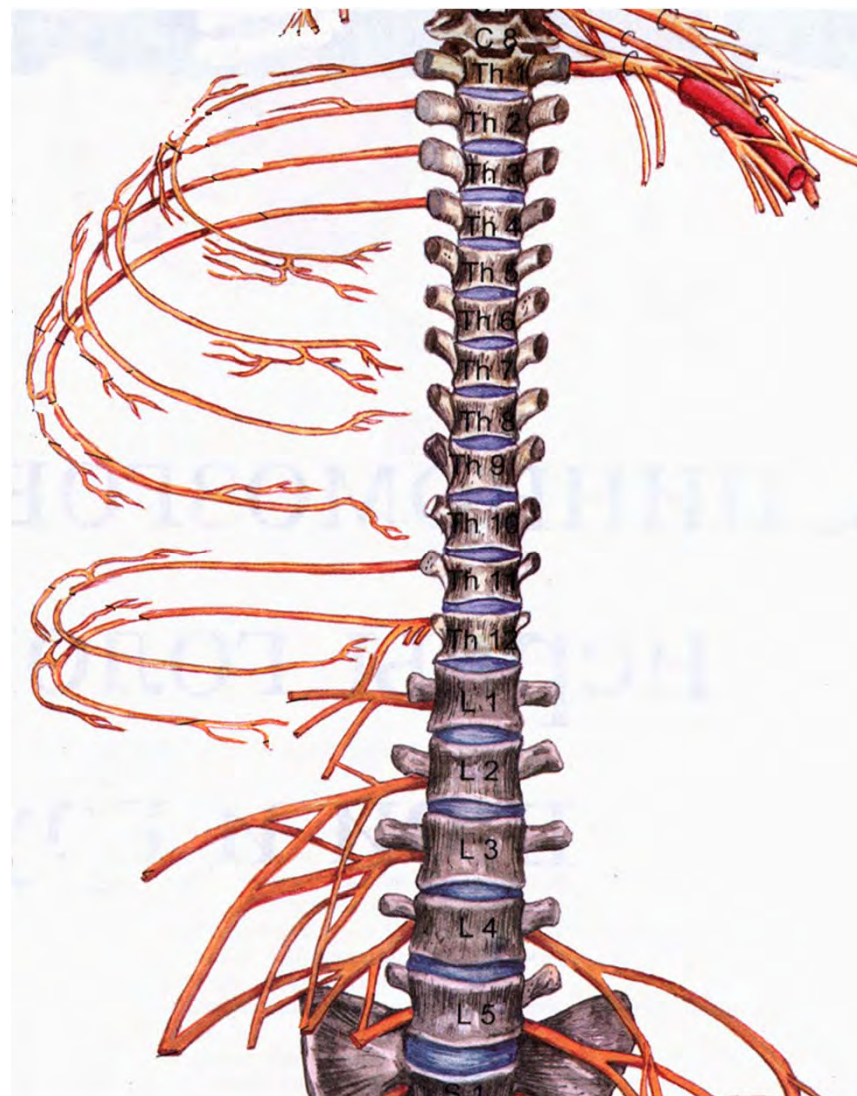

Шейное сплетение

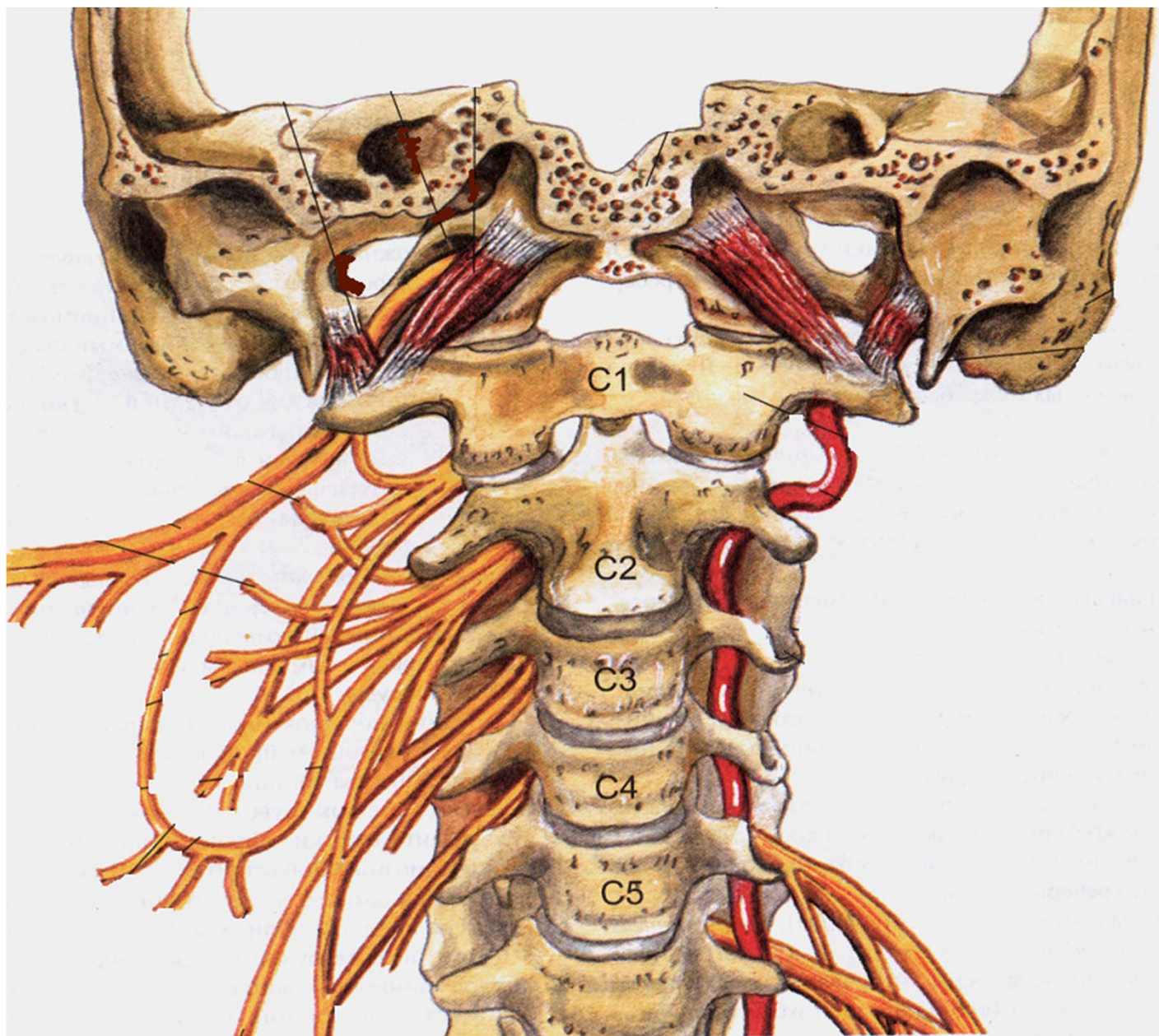

Плечевое сплетение

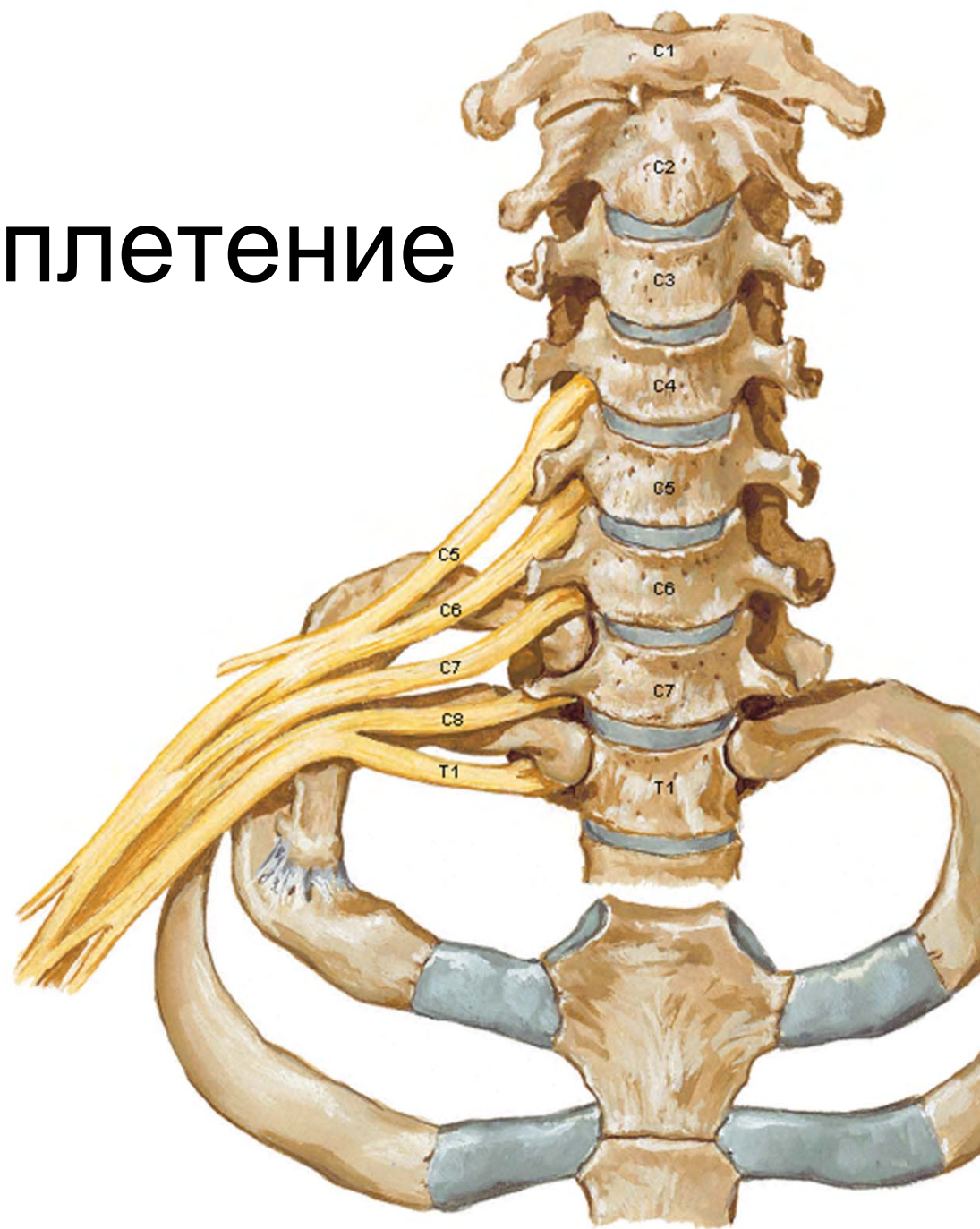

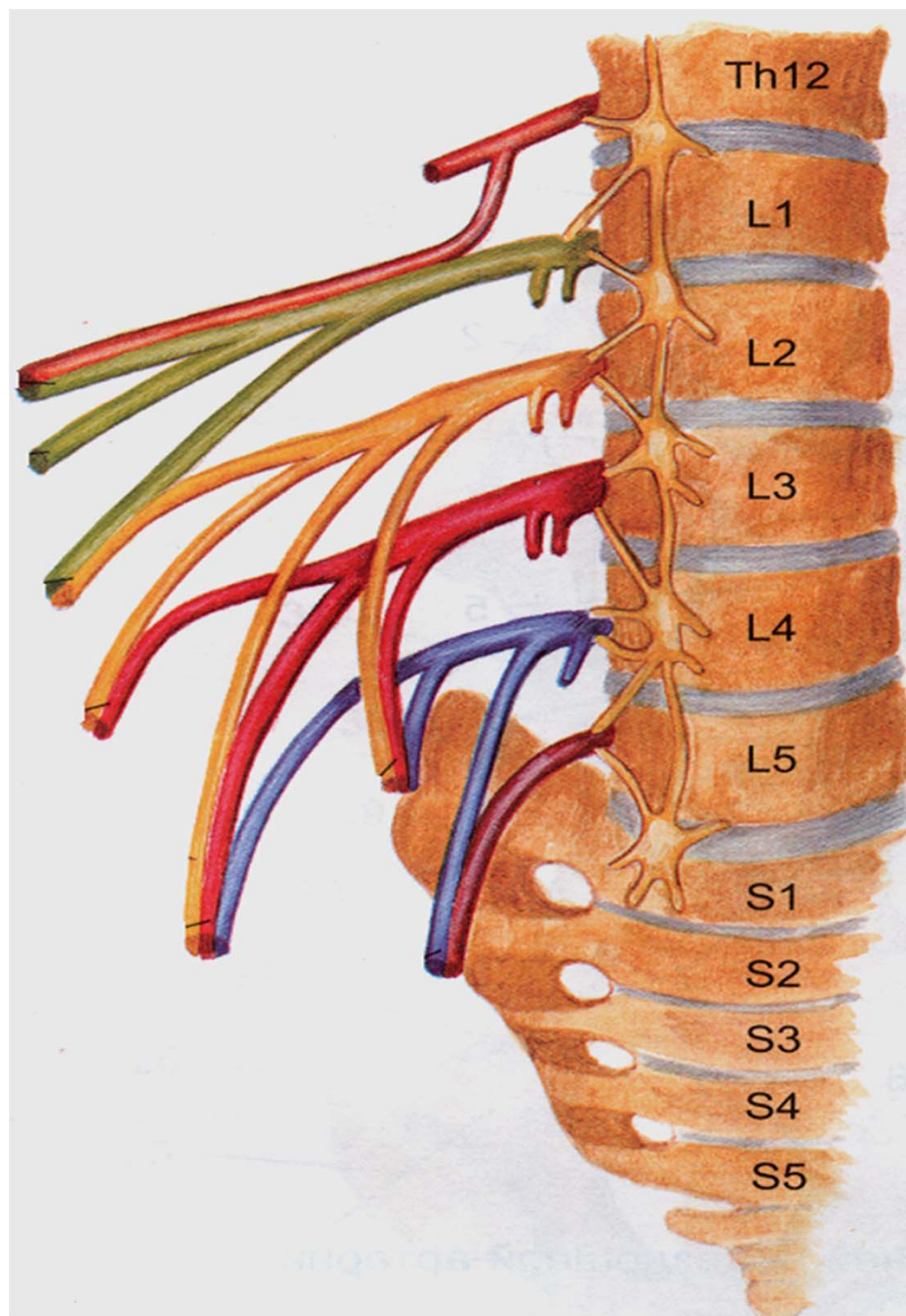

Поясничное сплетение

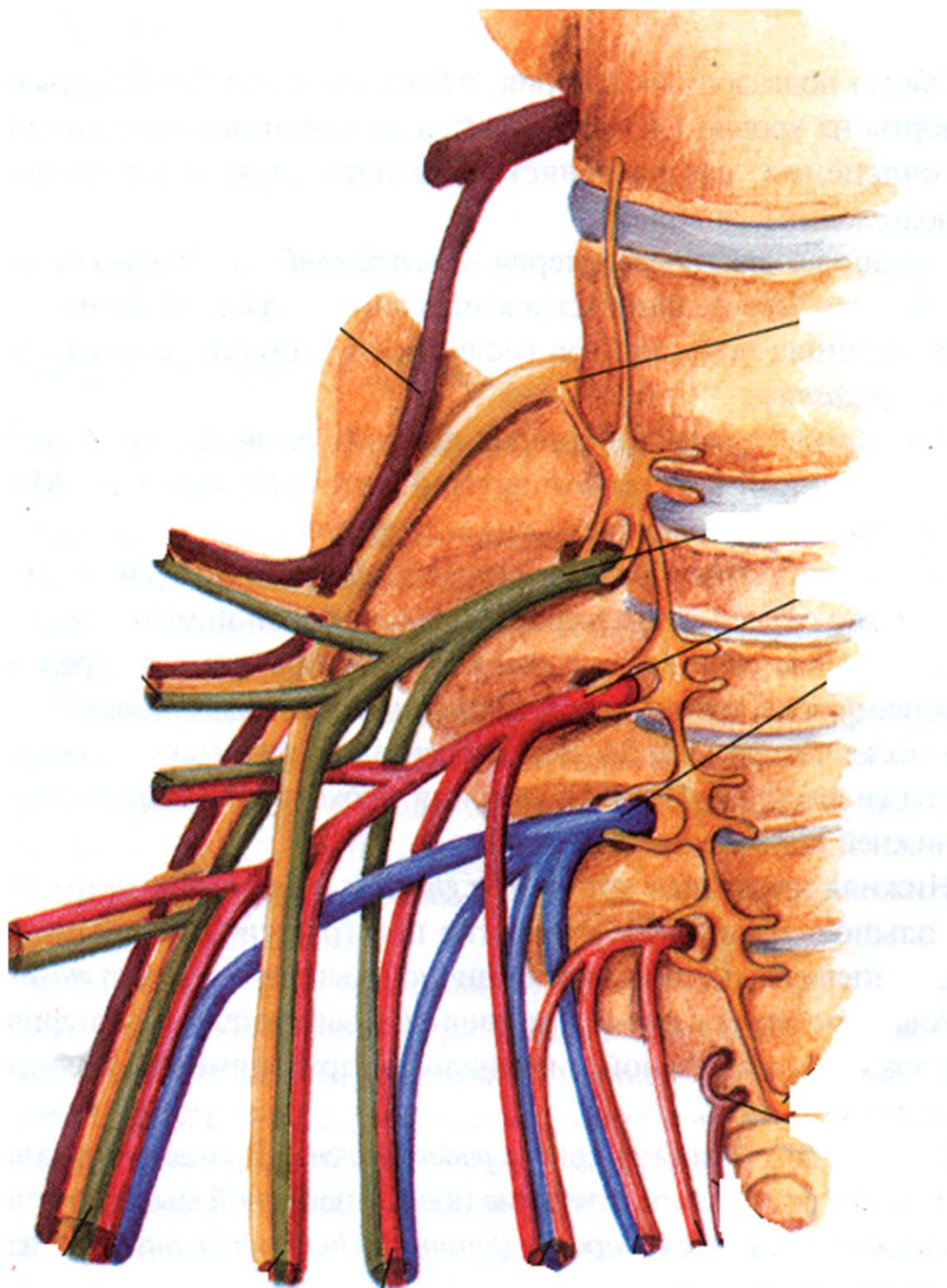

Крестцовое сплетение

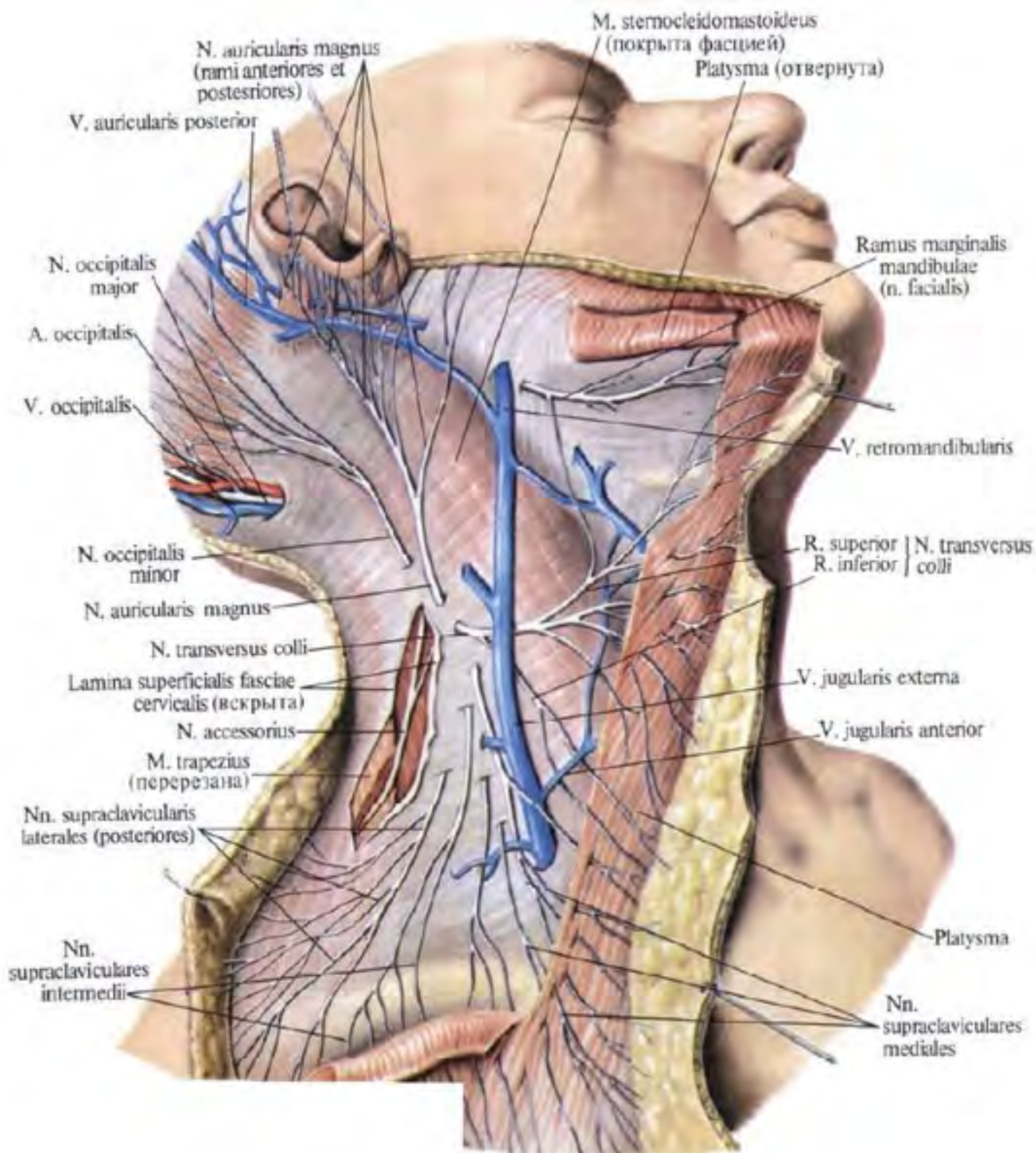

R. muscularis (κ m. rectus capitis anterior)

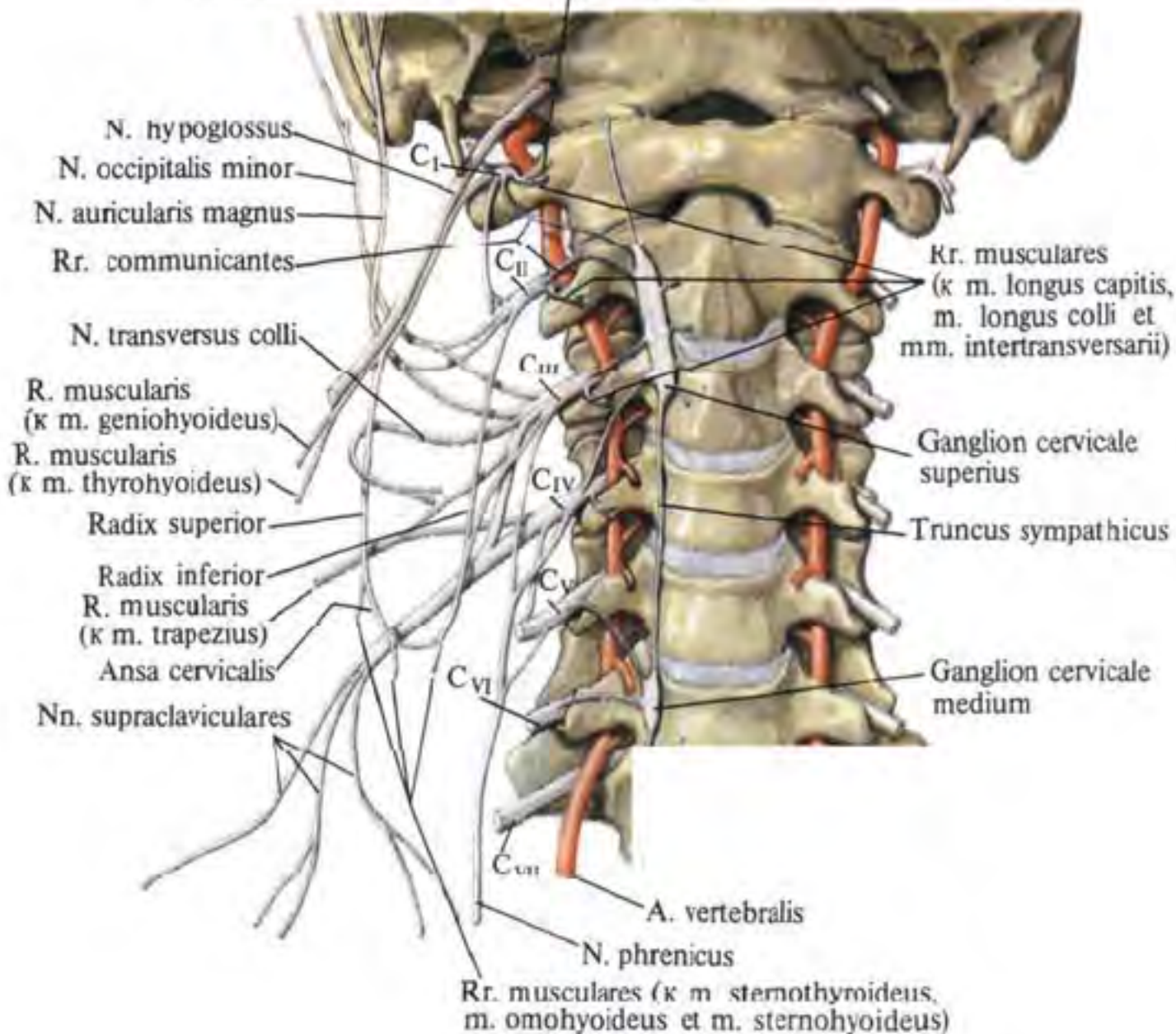

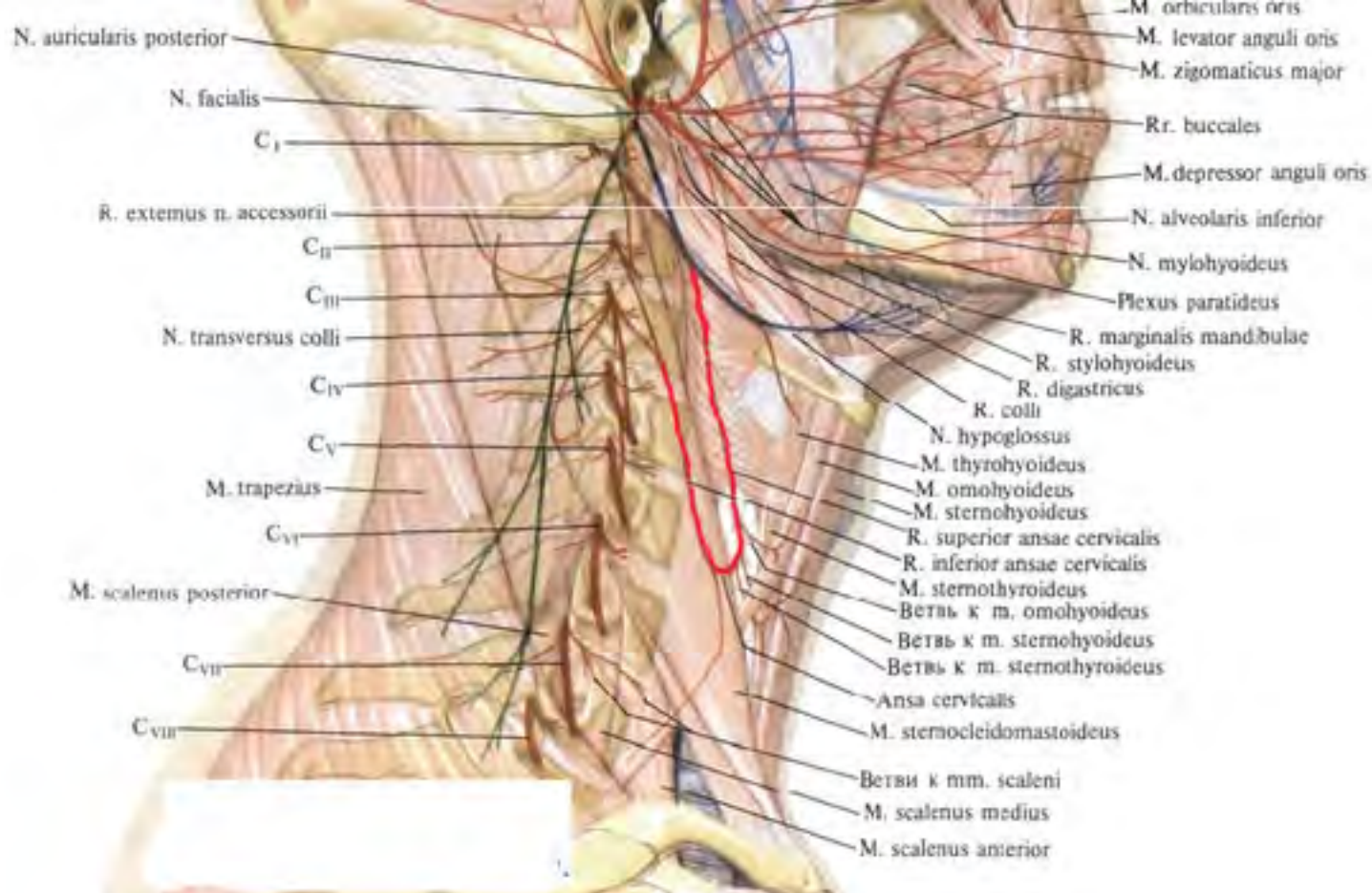

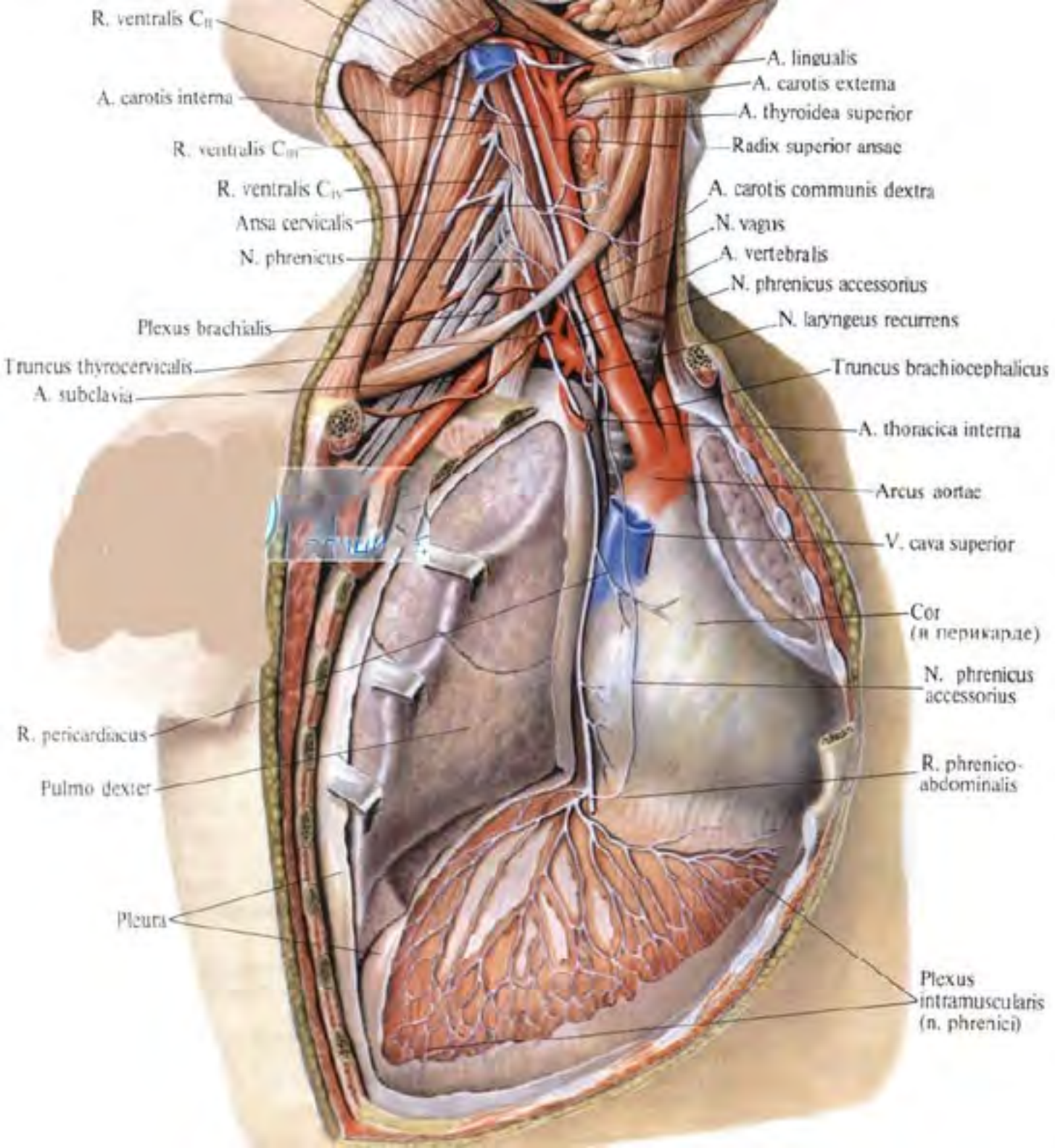

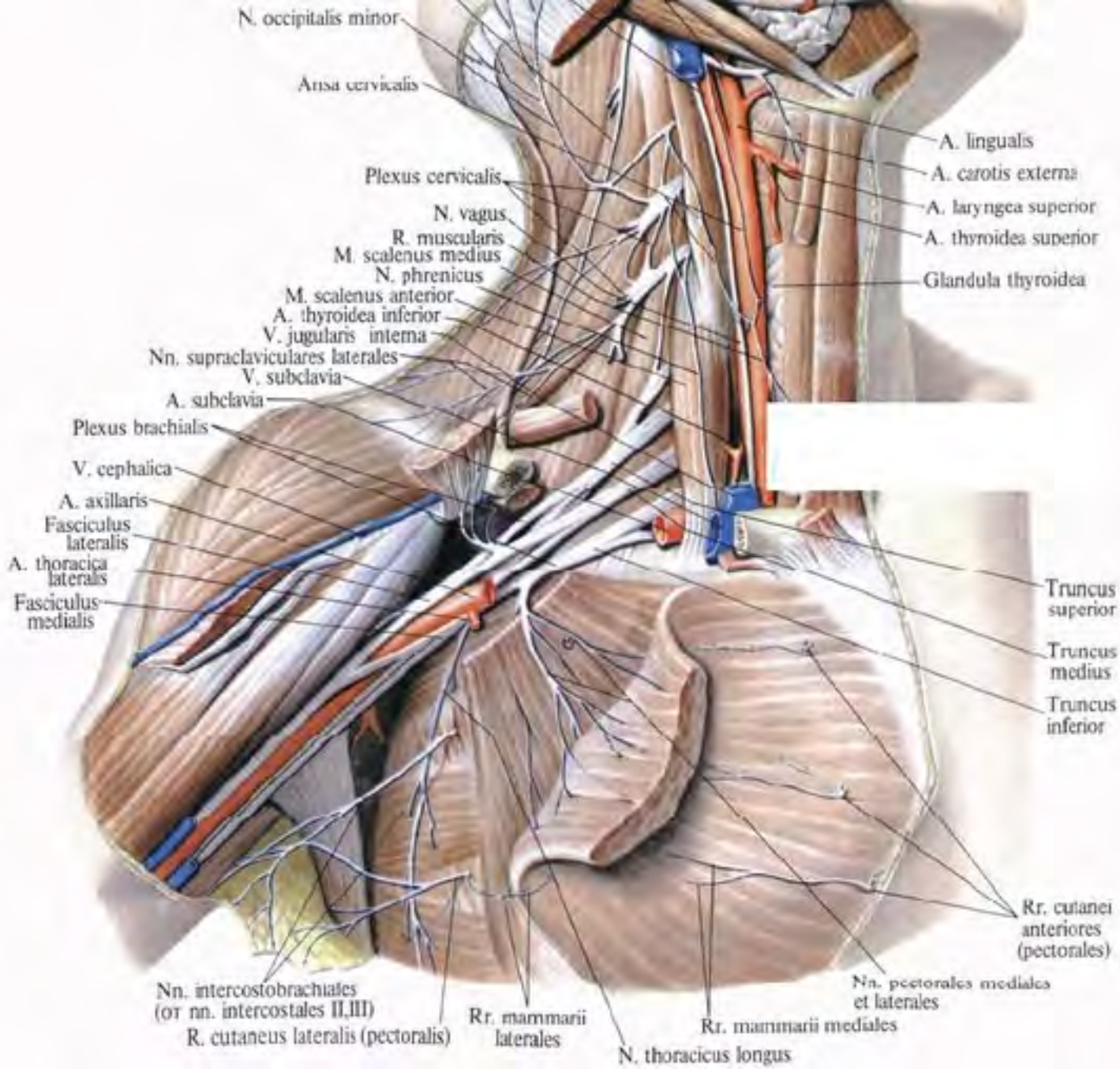

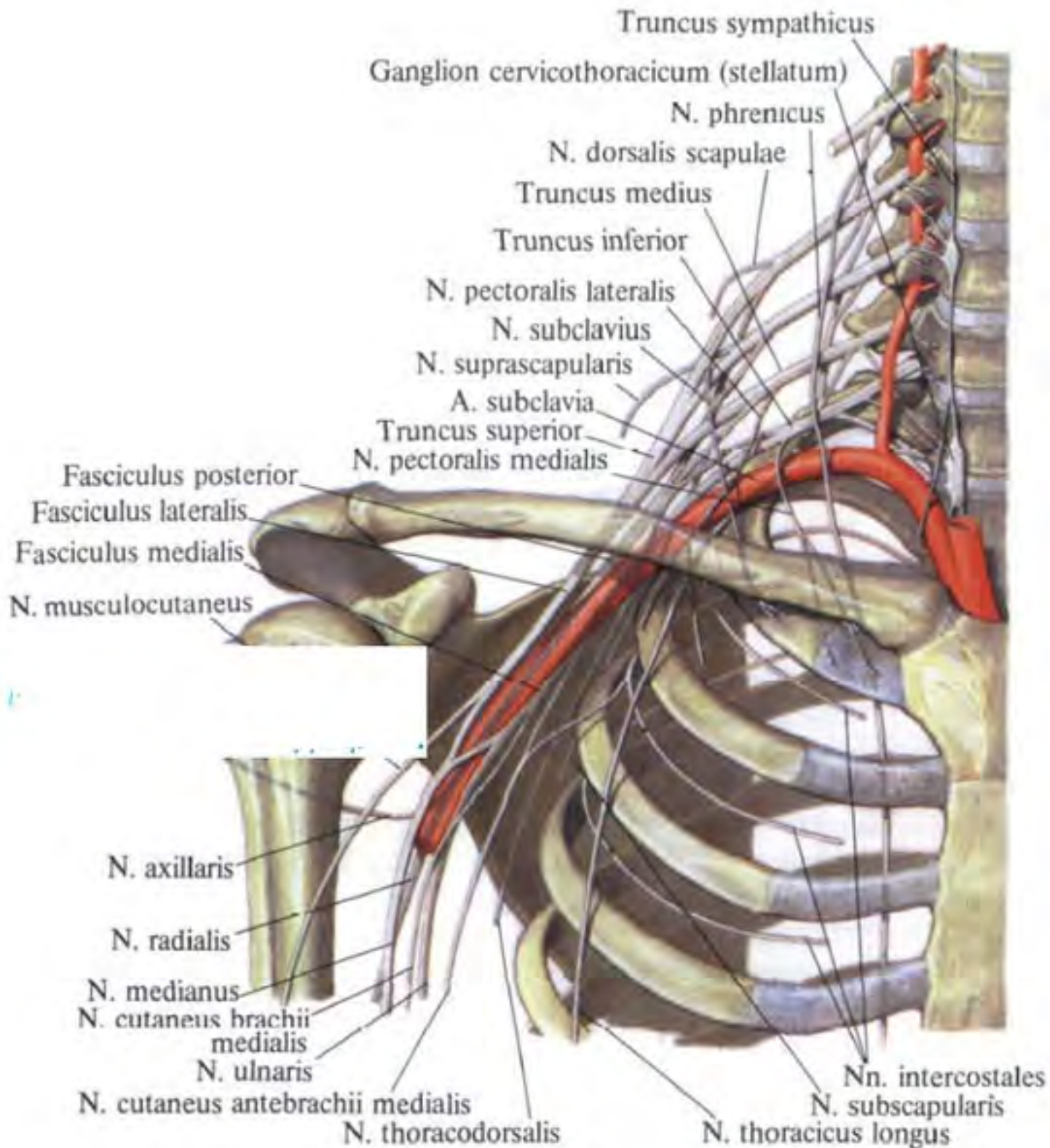

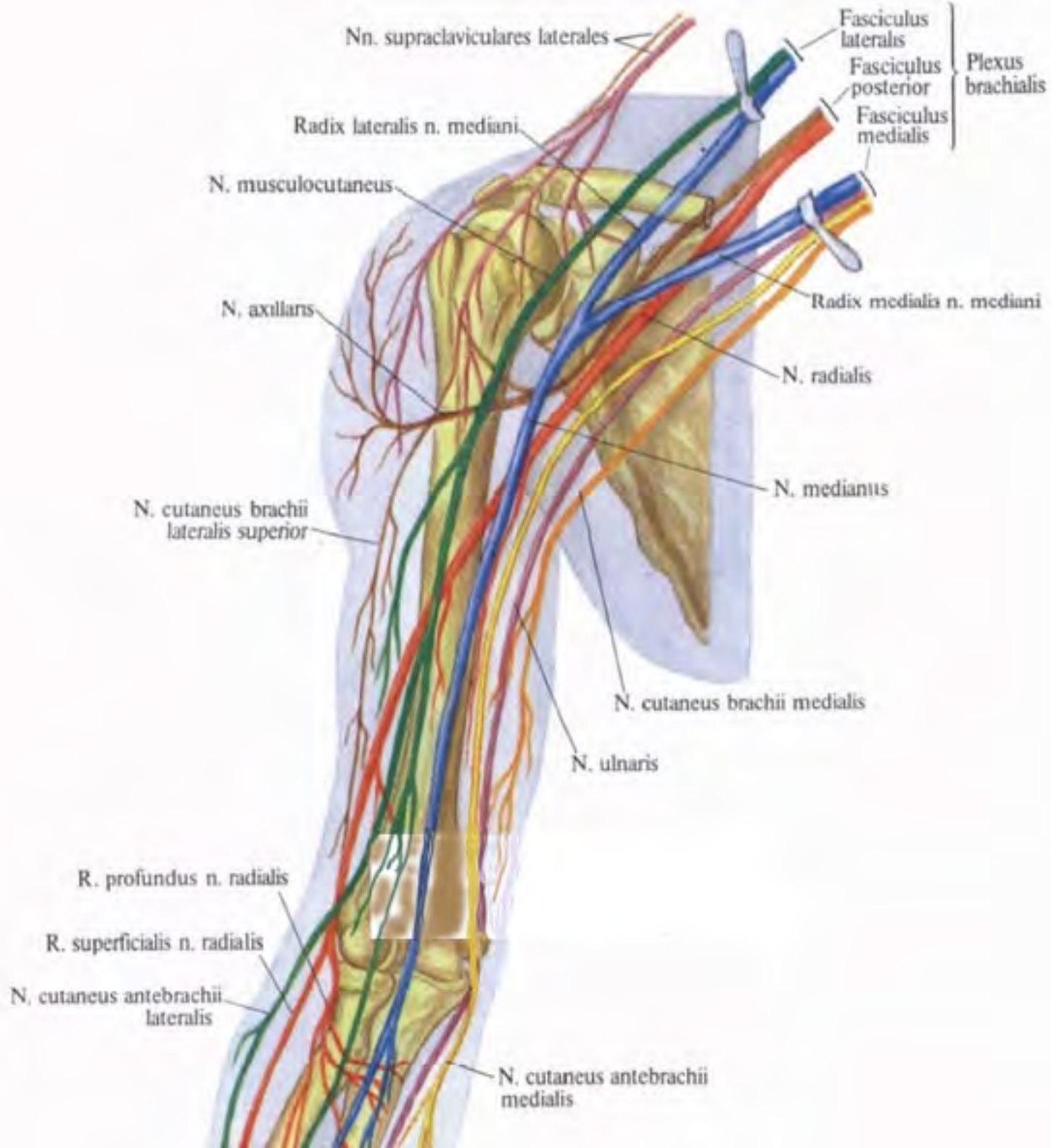

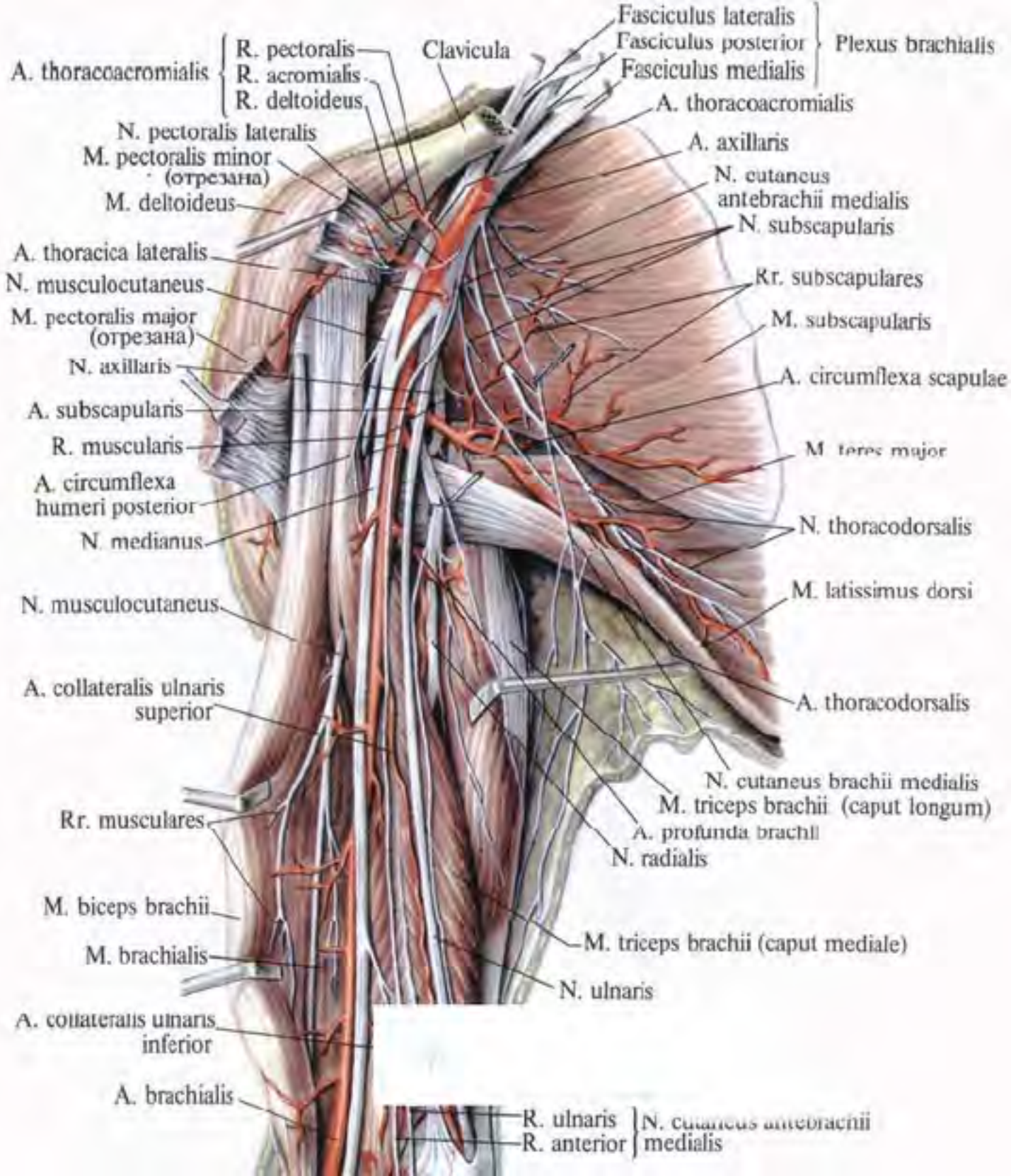

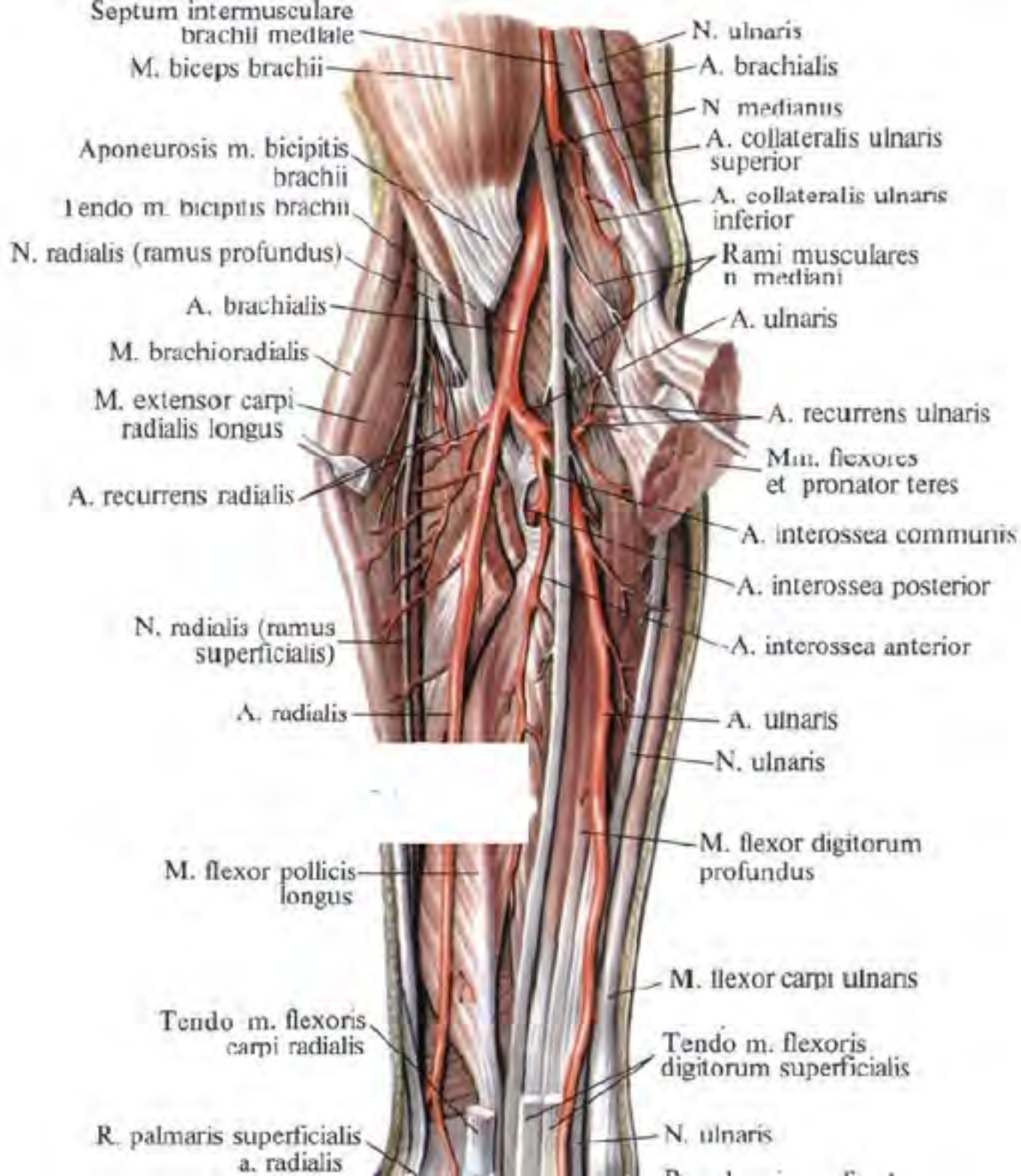

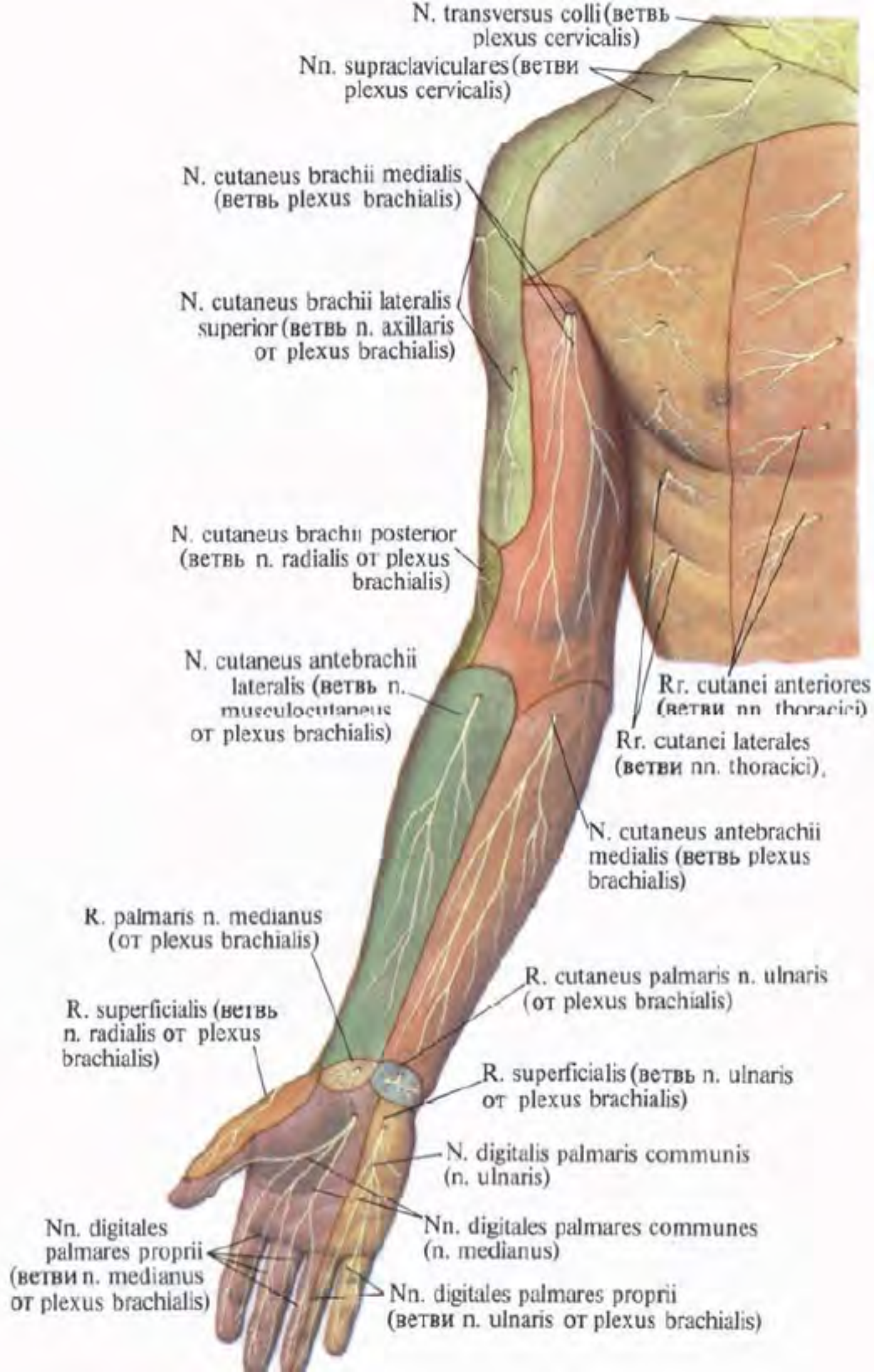

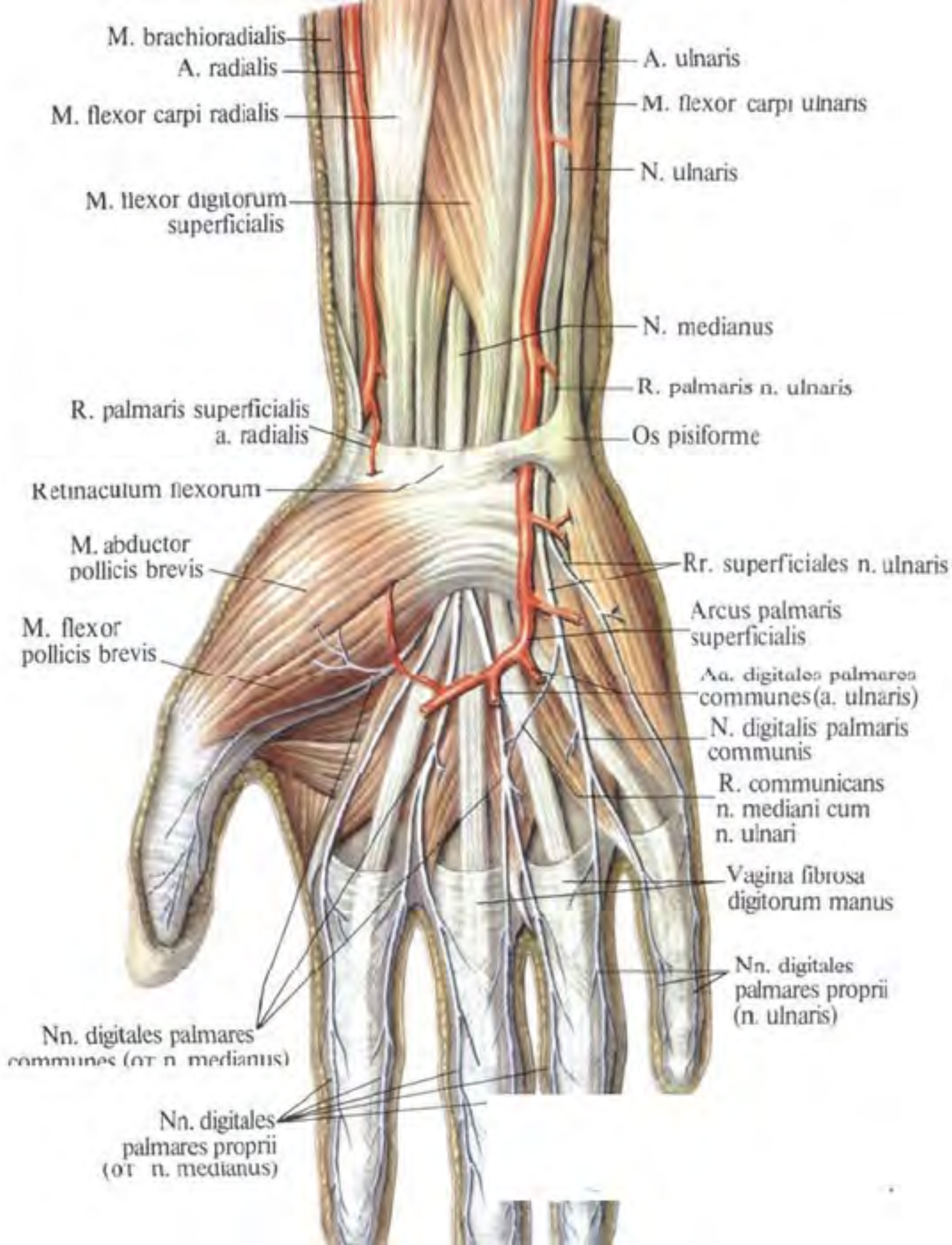

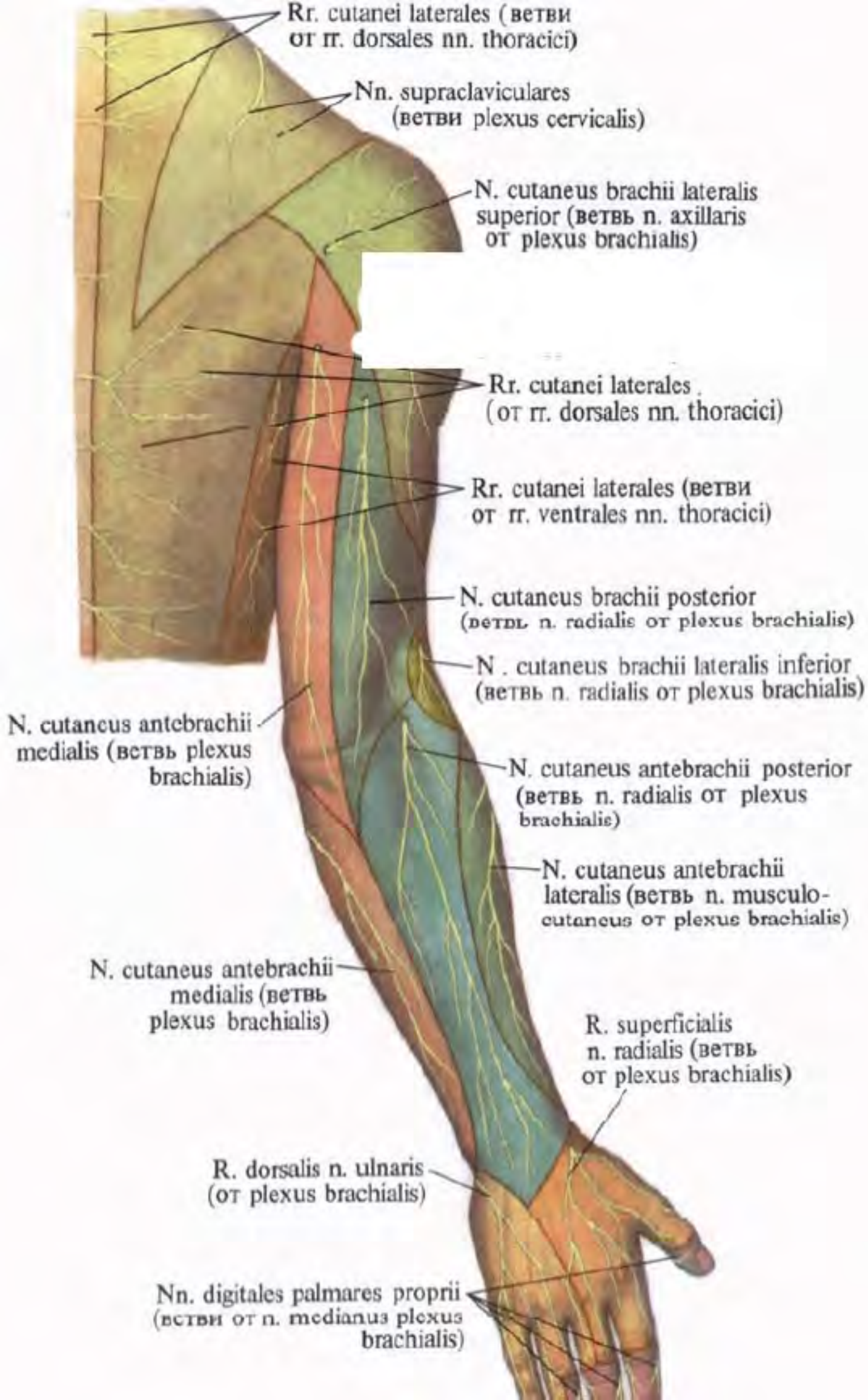

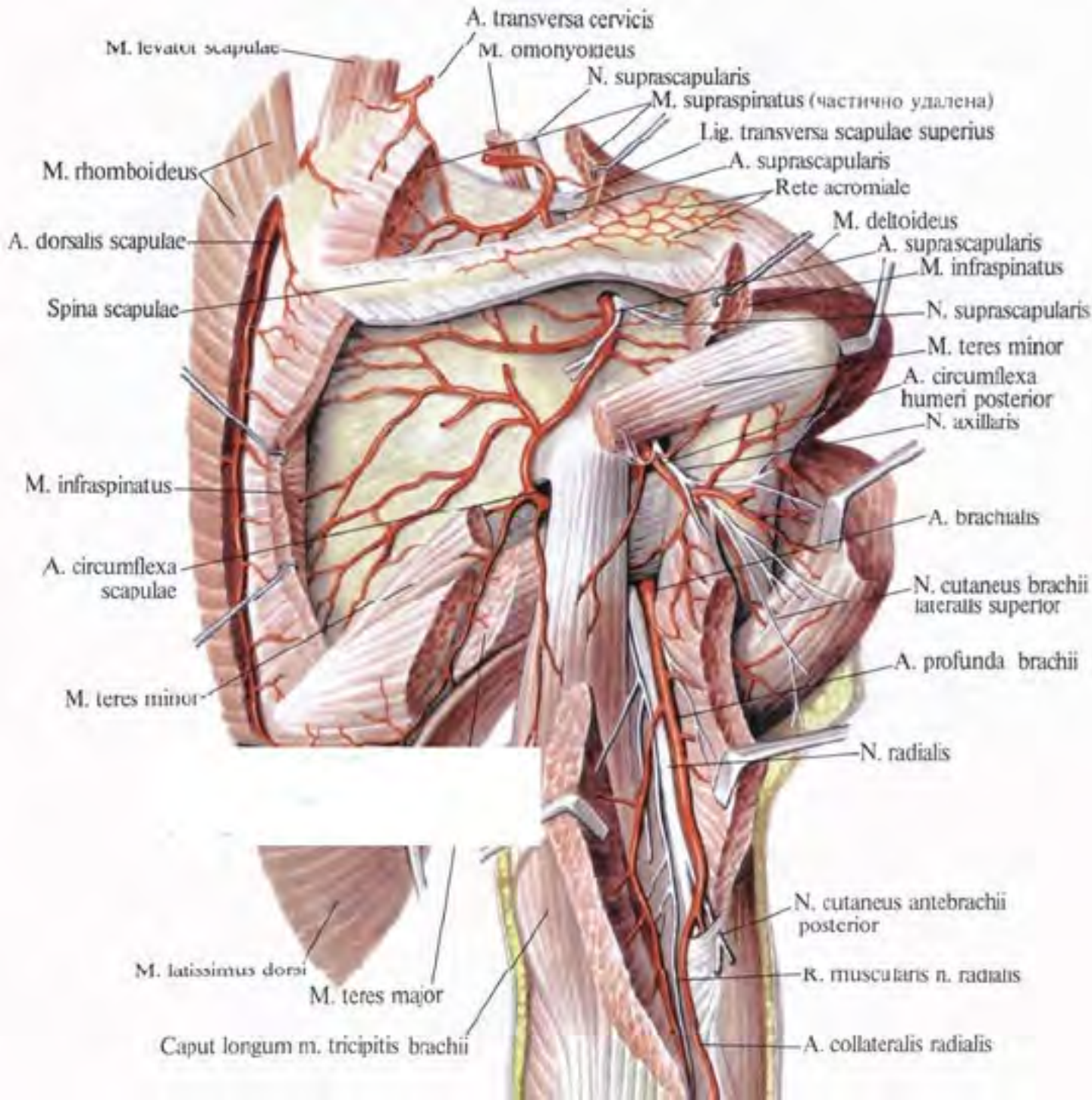

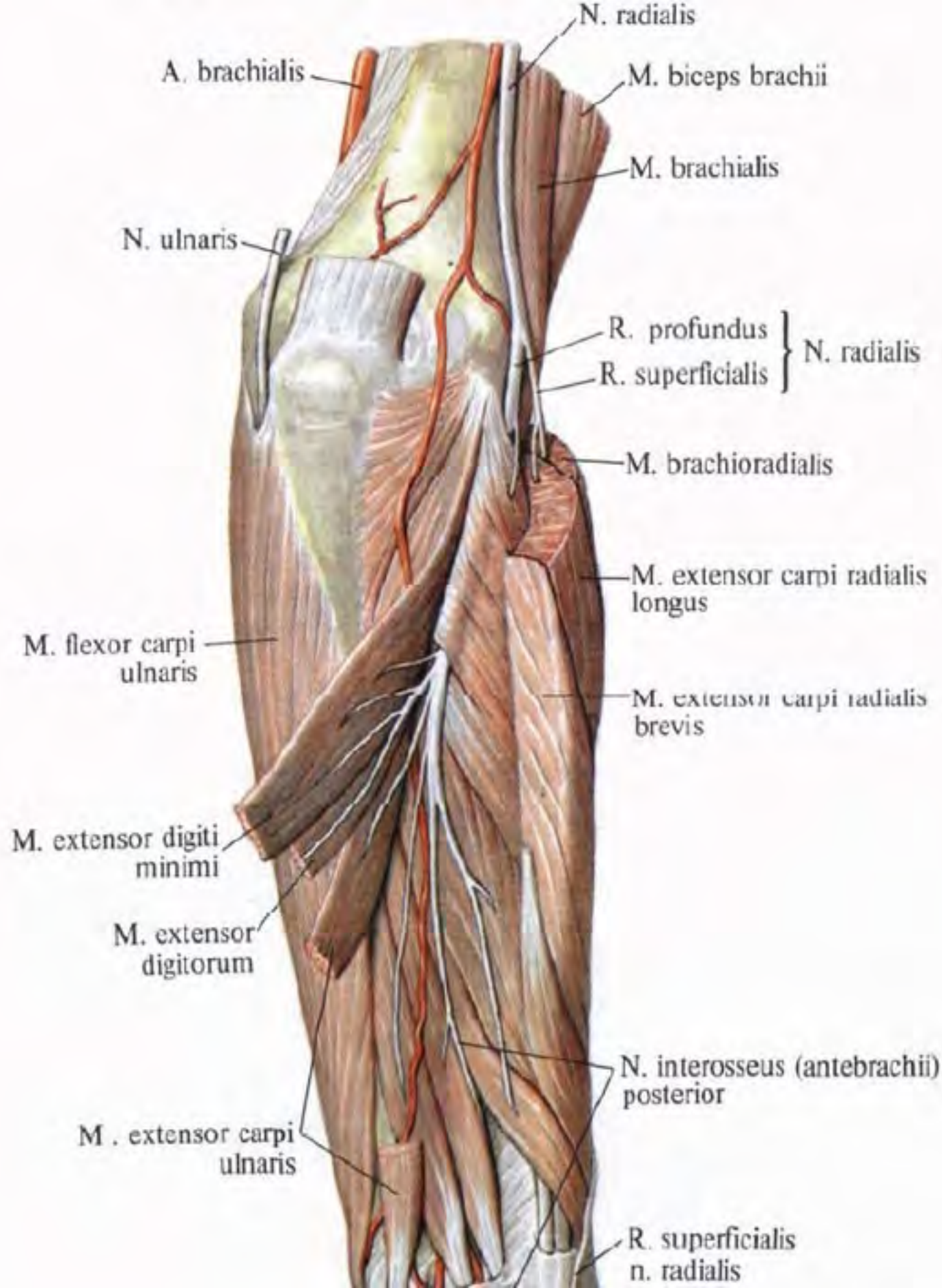

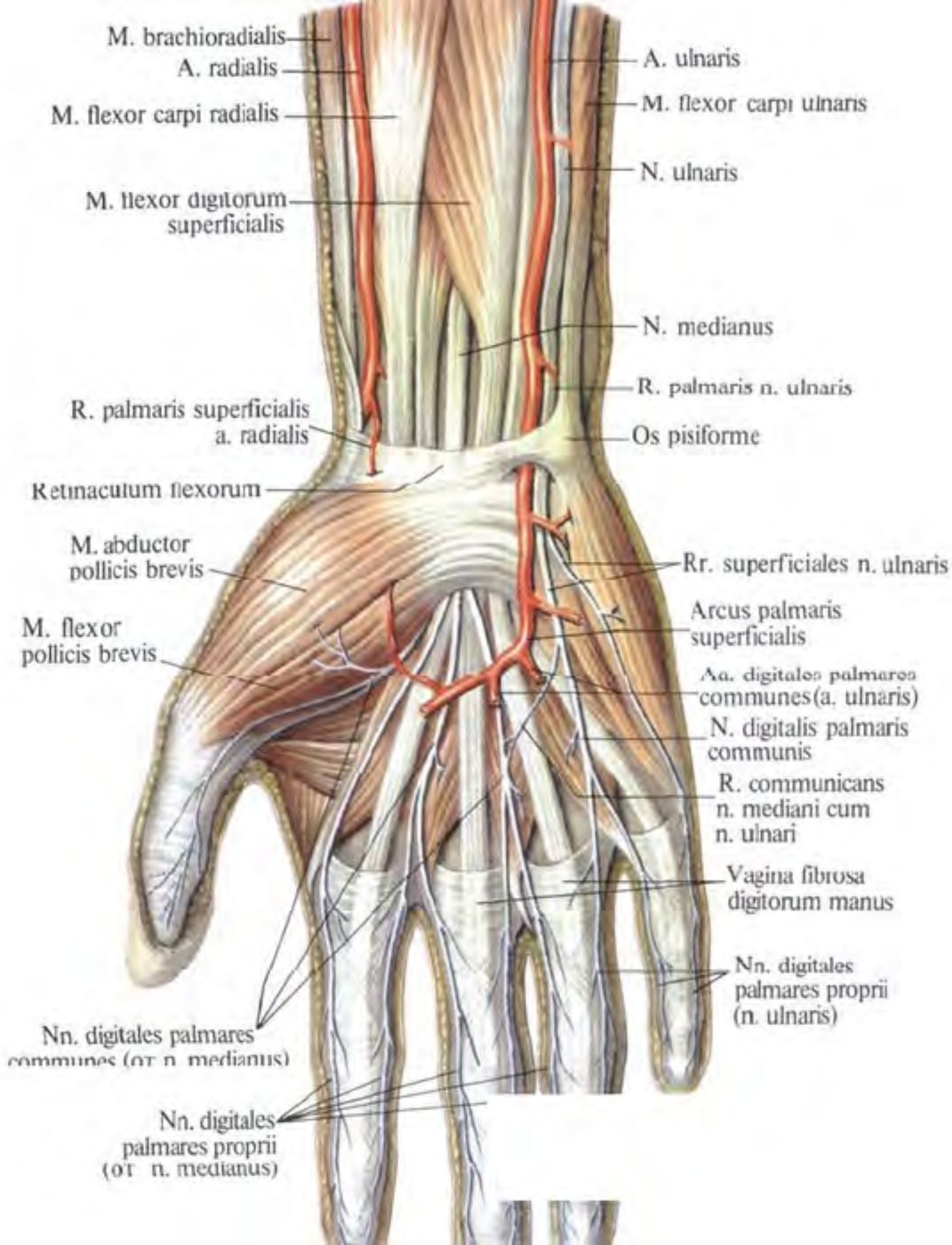

Поясничное сплетение



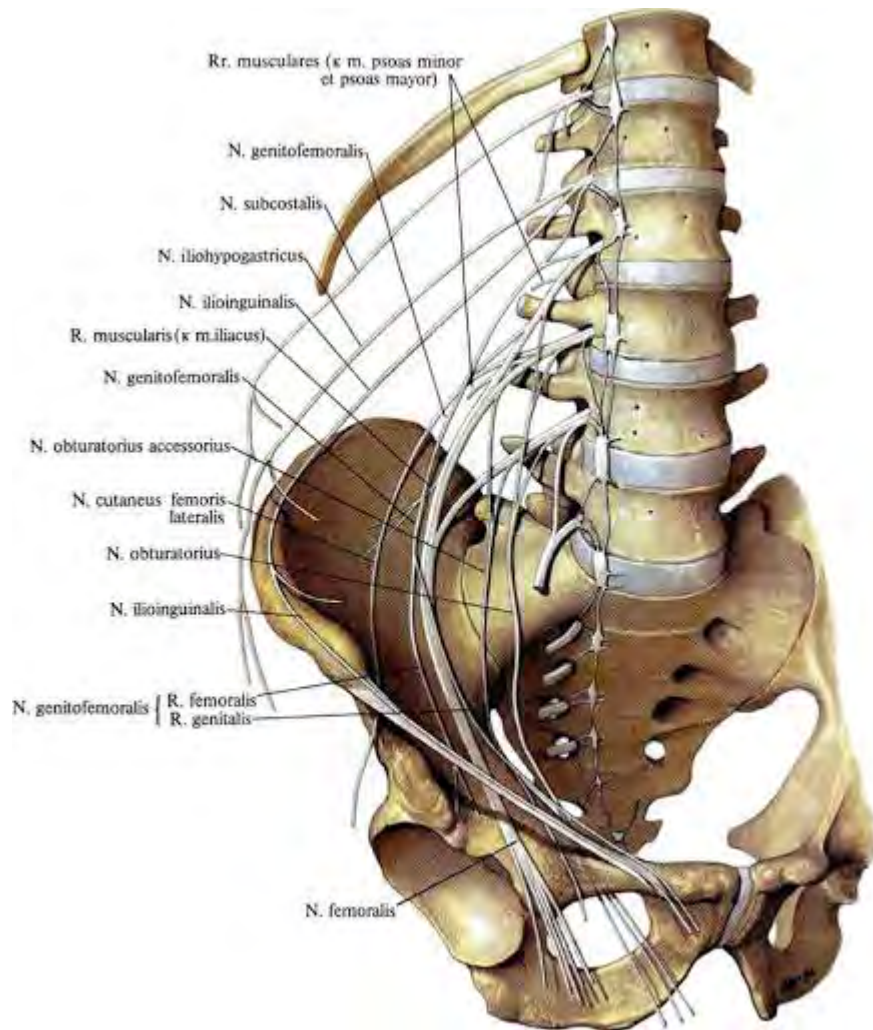

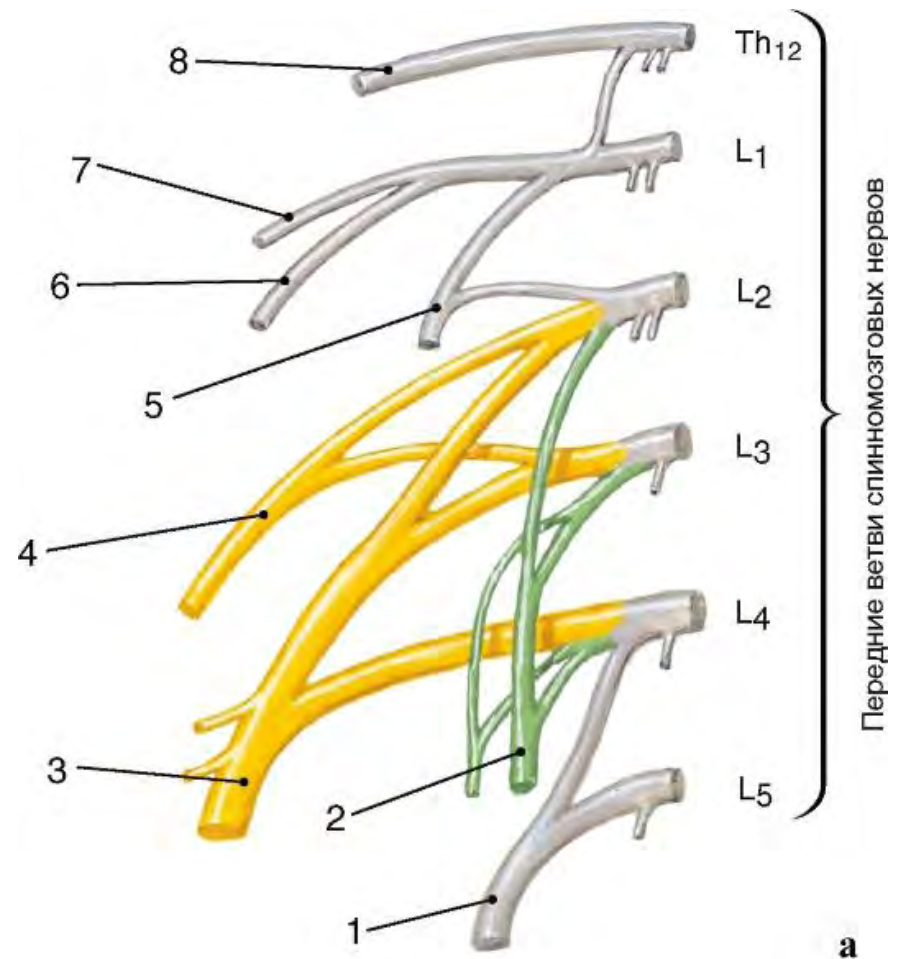

Поясничное сплетение



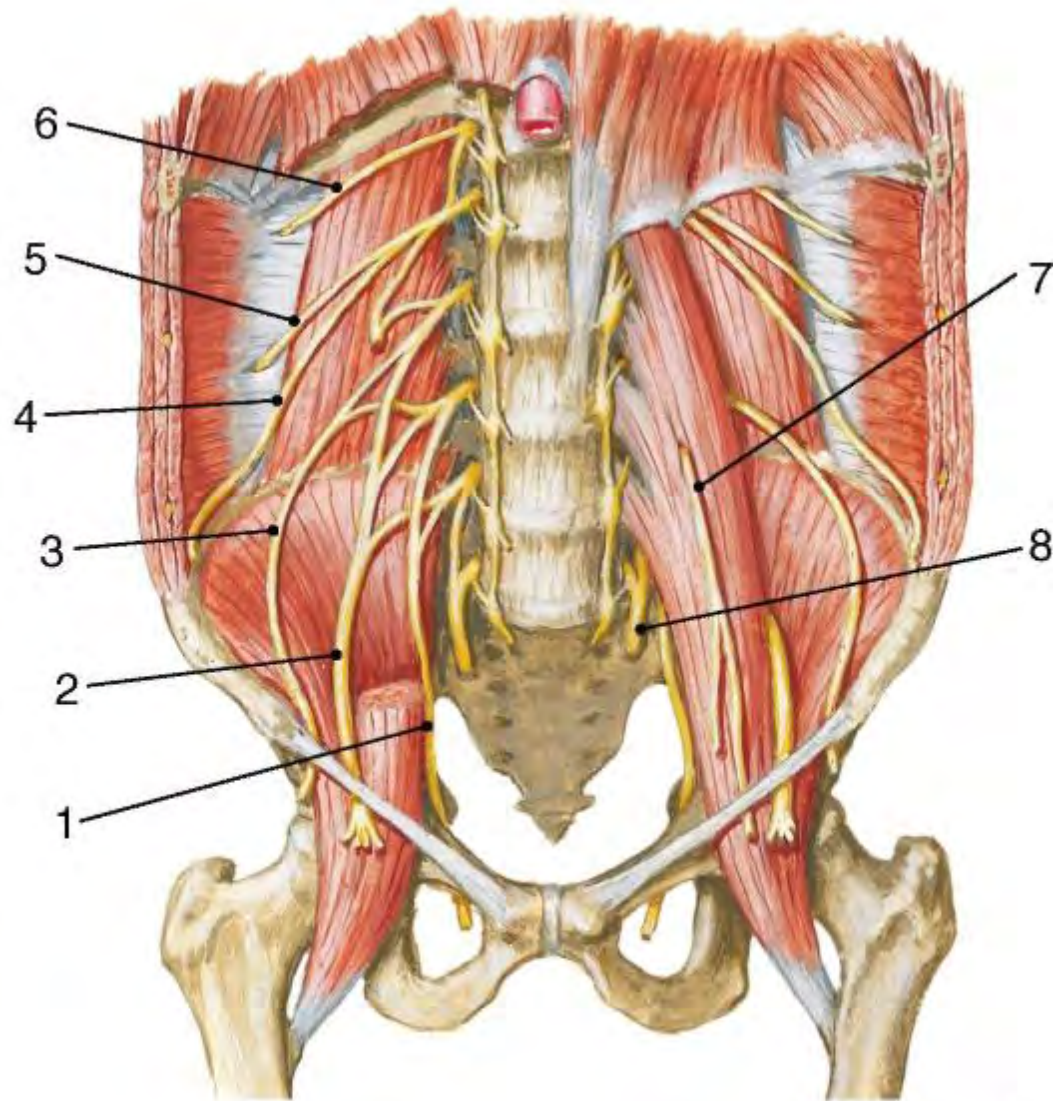

Подвздошно-подчревный нерв



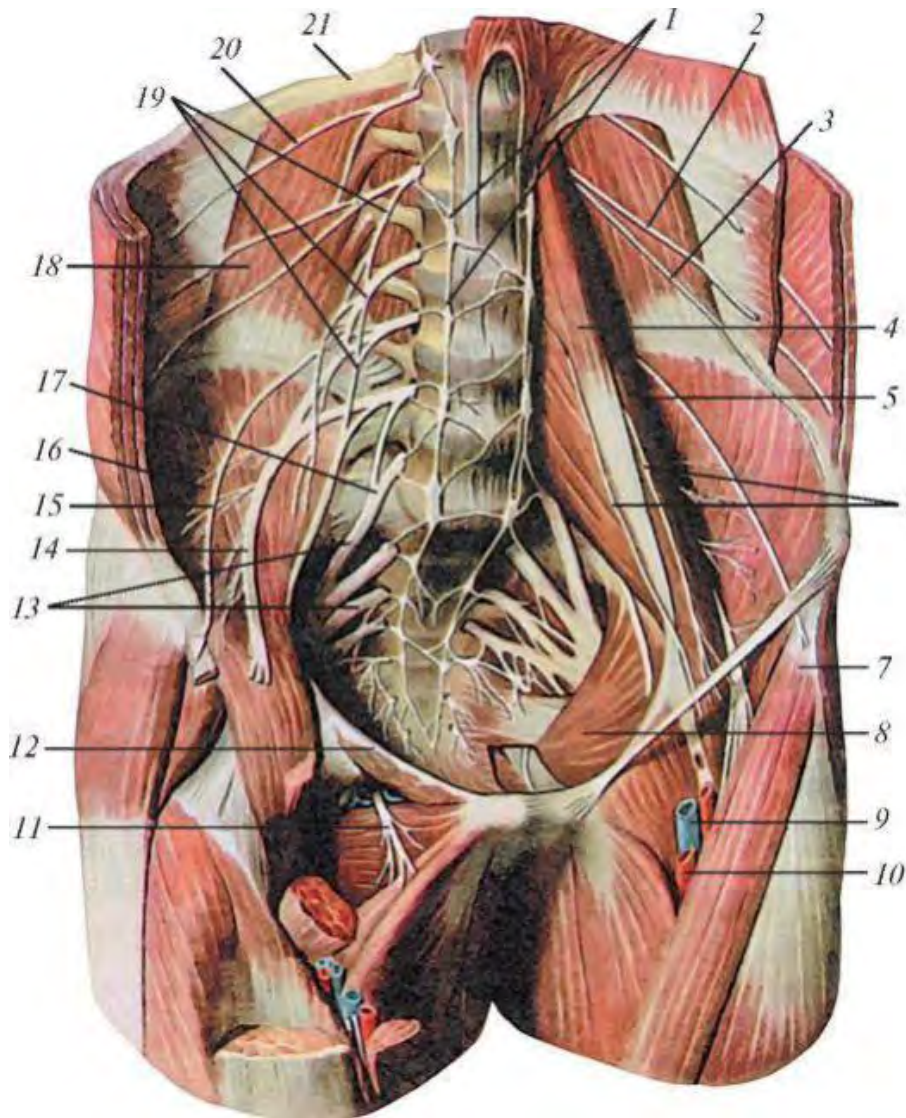

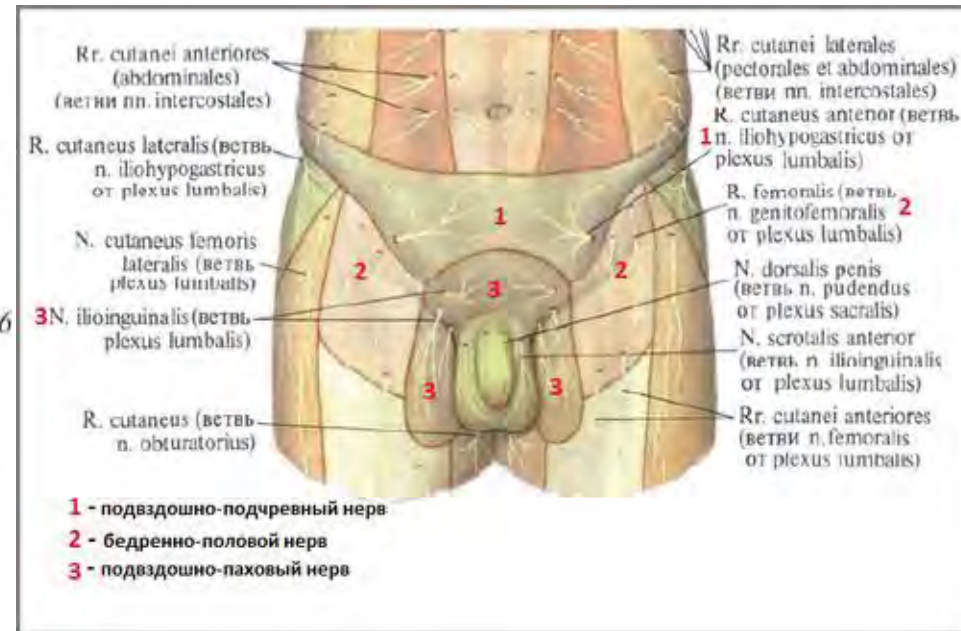

Подвздошно-паховый нерв



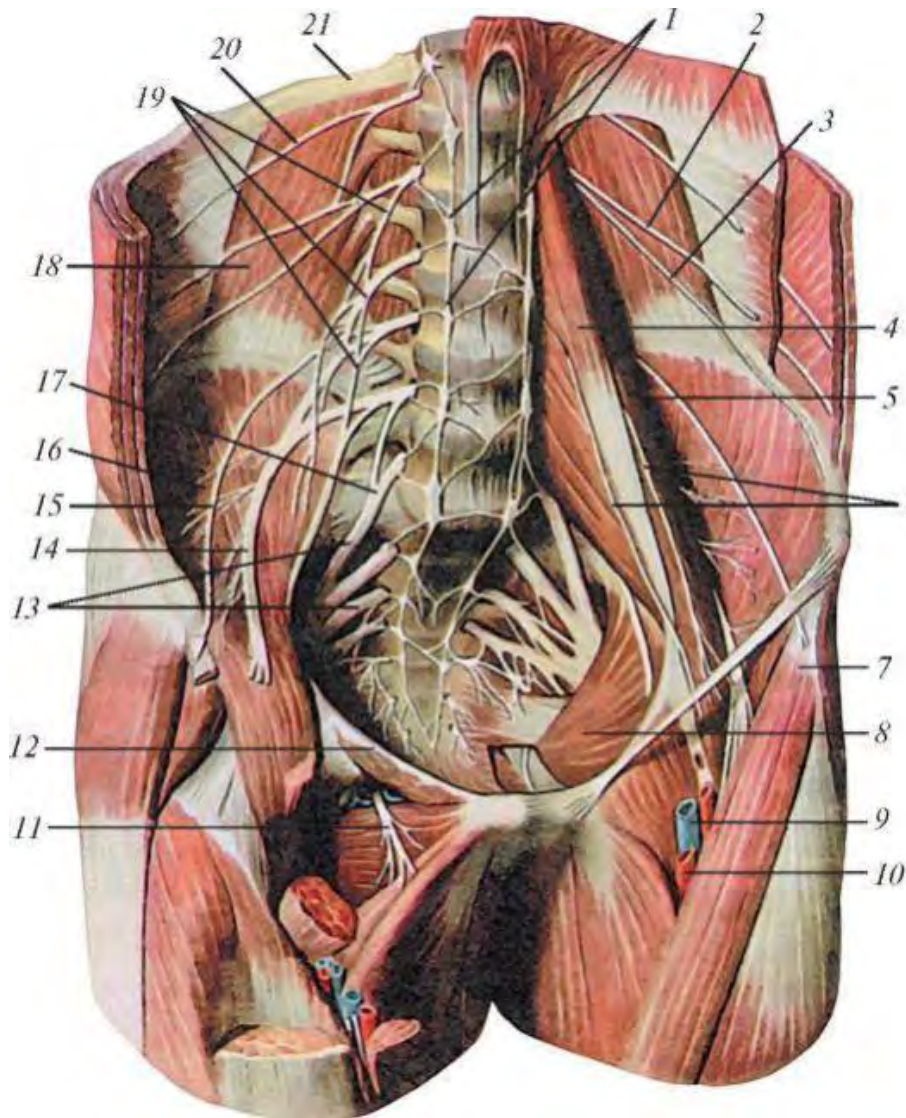

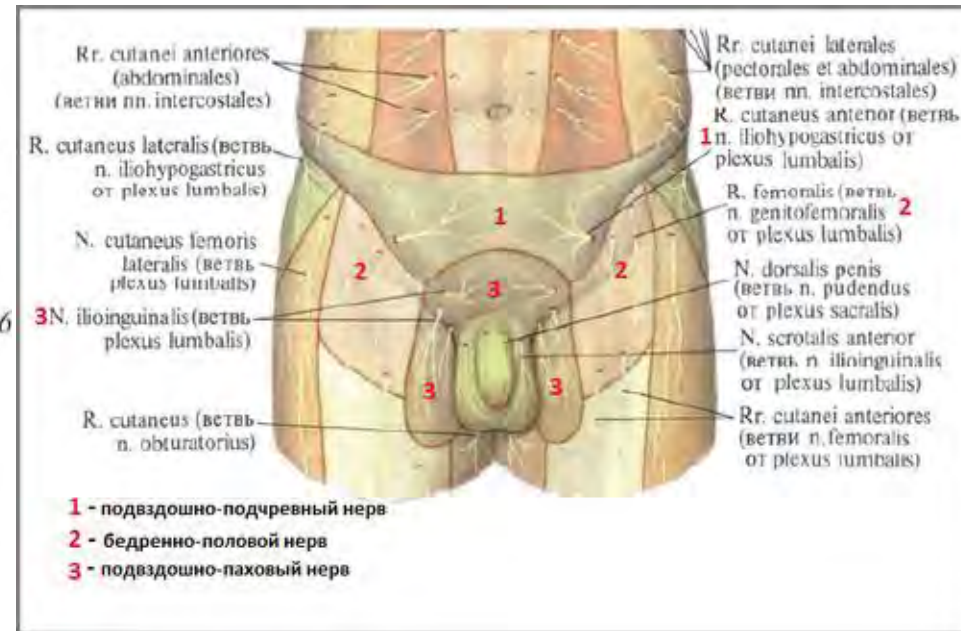

Бедренно-половой нерв



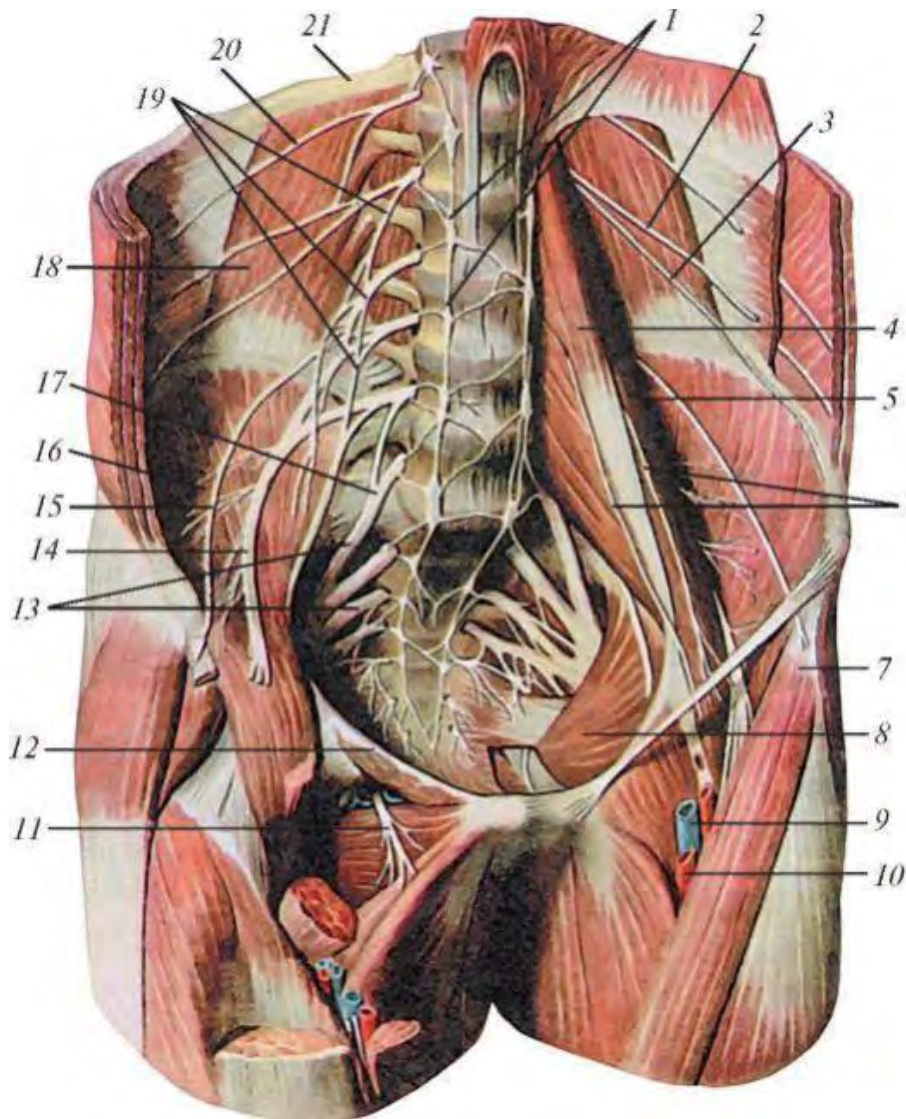

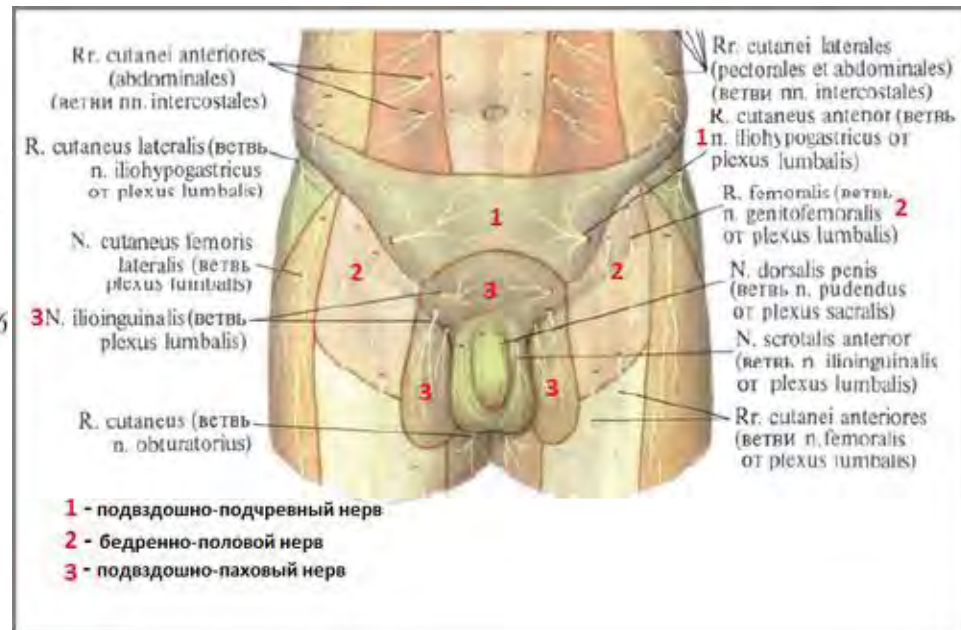

Латеральный кожный нерв бедра





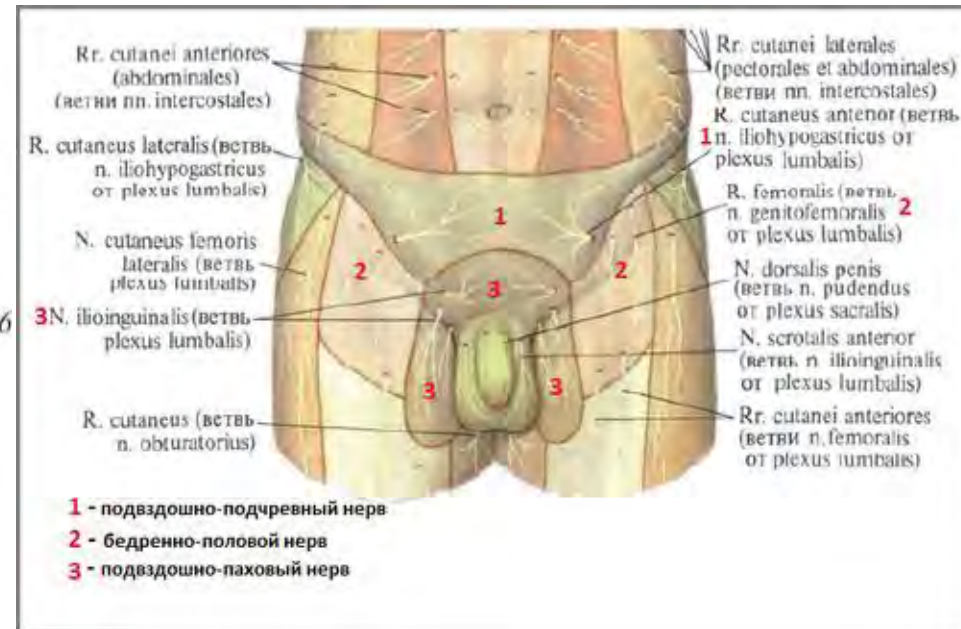

Бедренный нерв



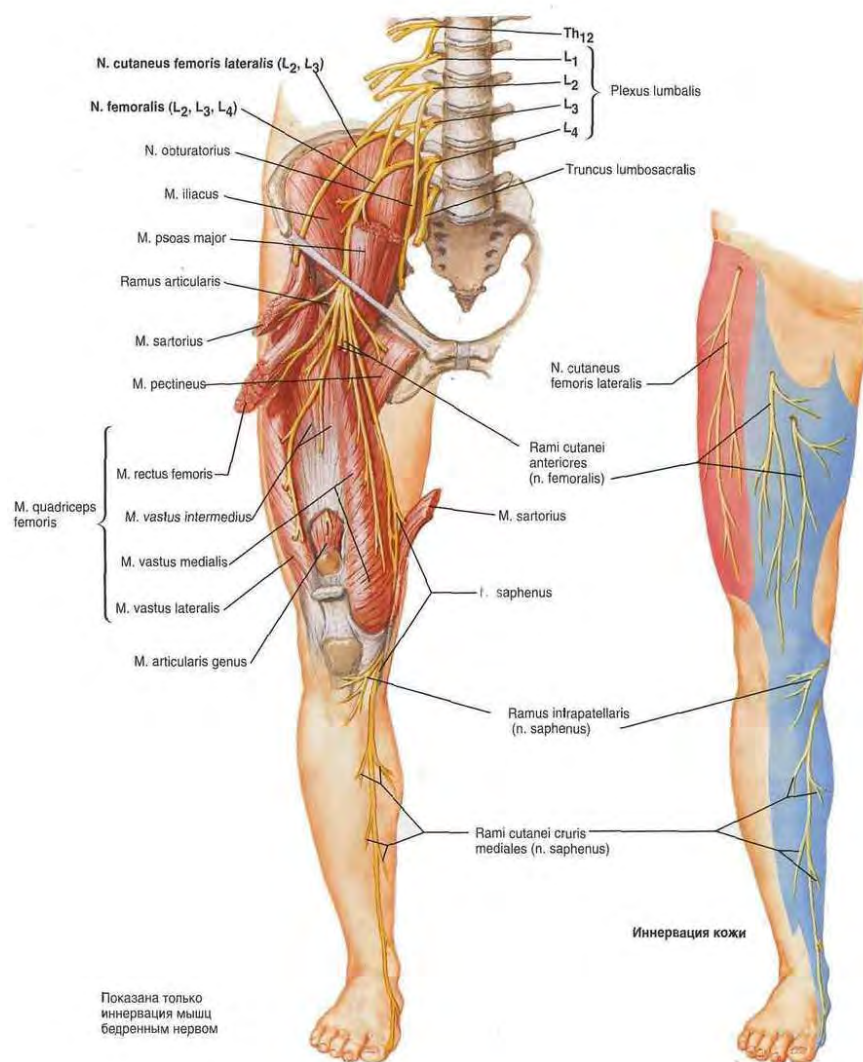

Запирательный нерв



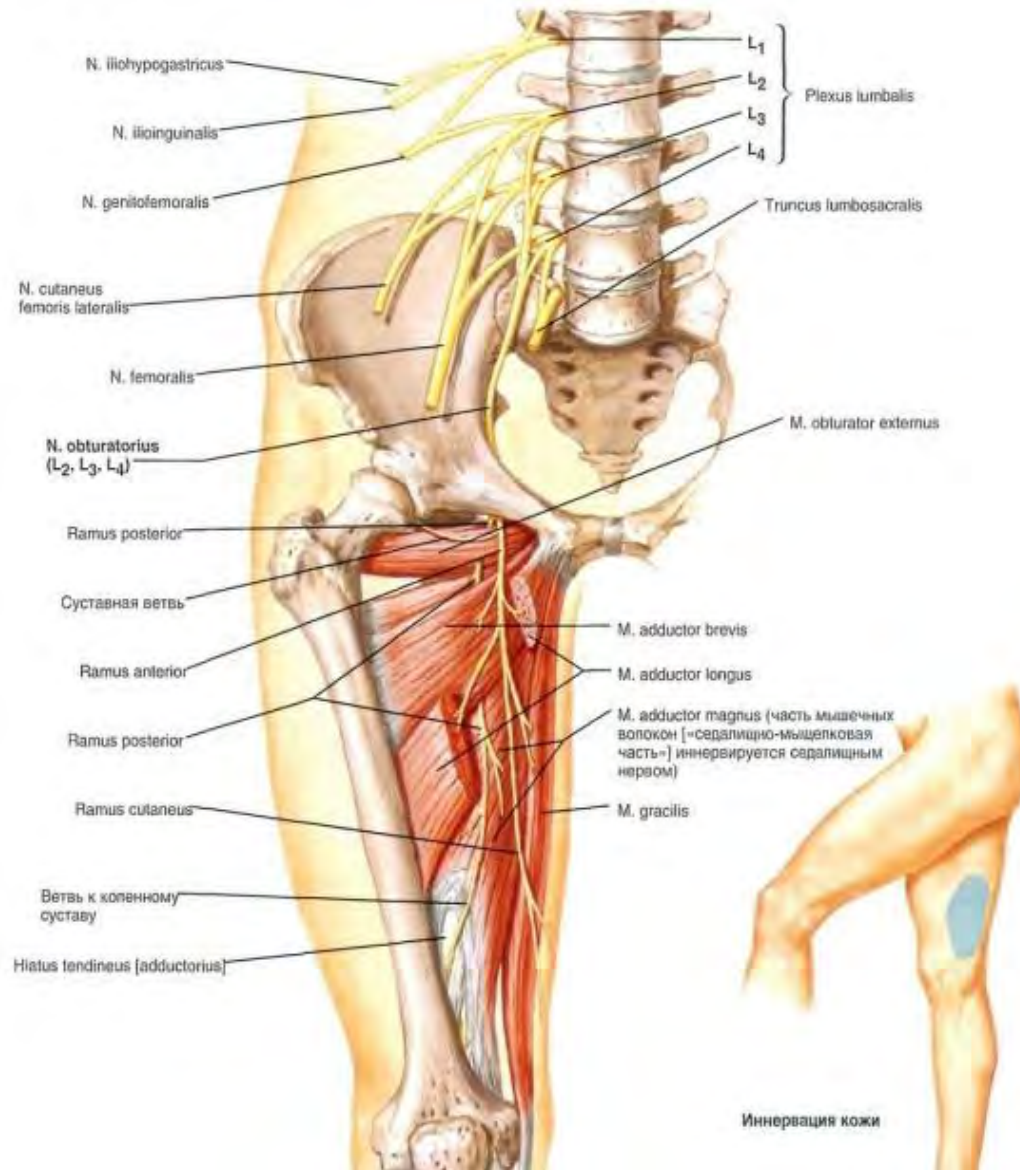

Крестцовое сплетение



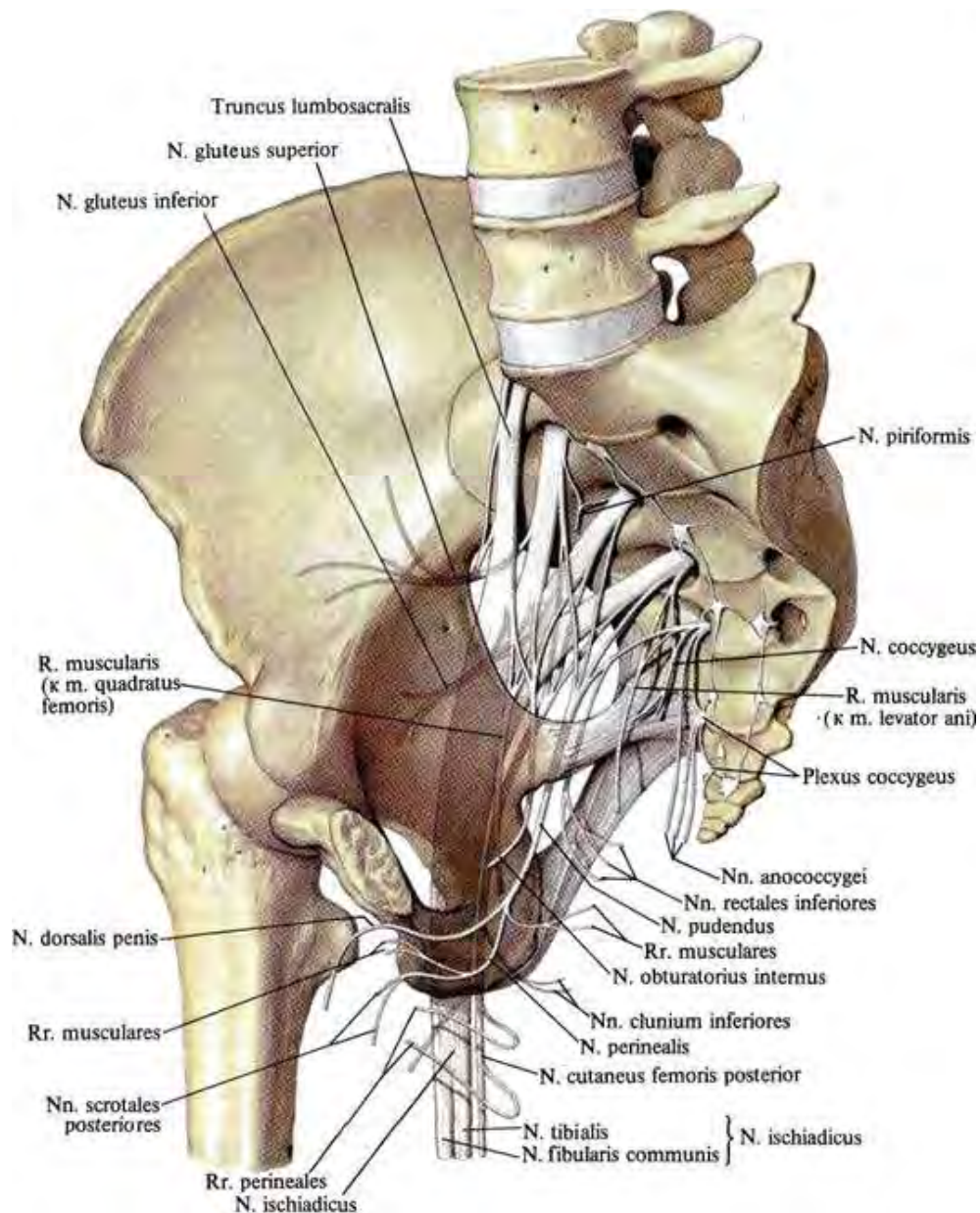

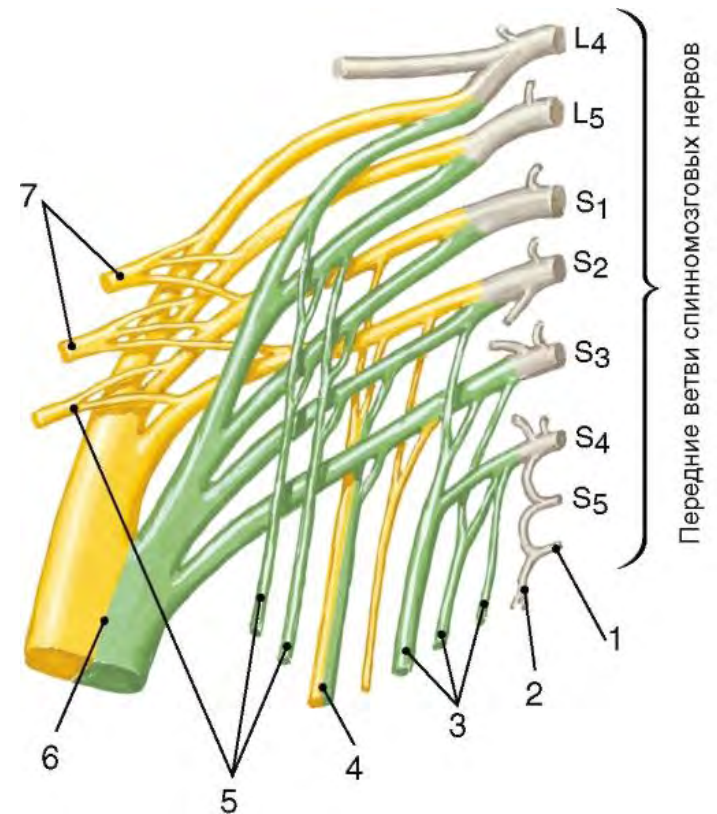

Крестцовое сплетение (мышечные ветви)



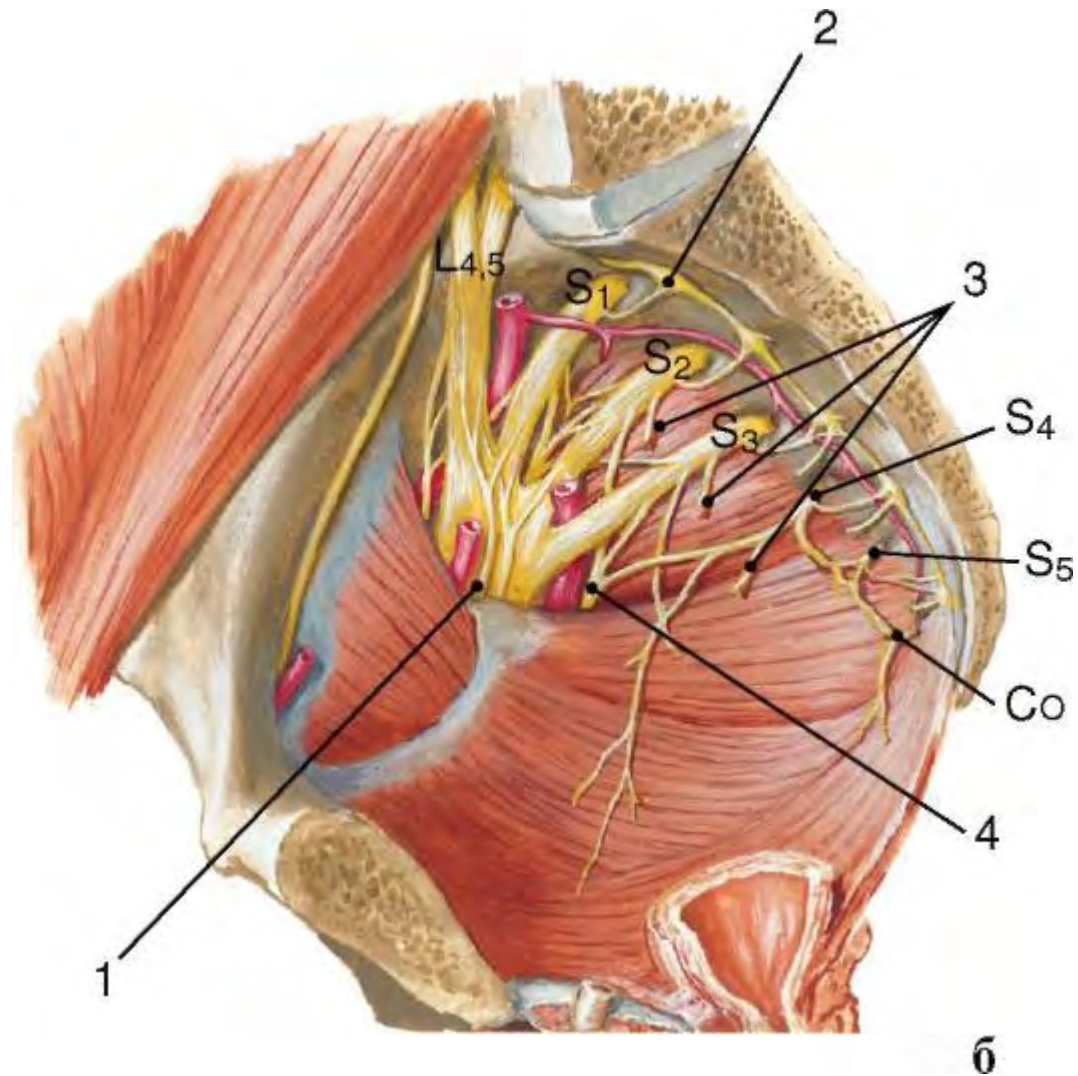

Ягодичные нервы



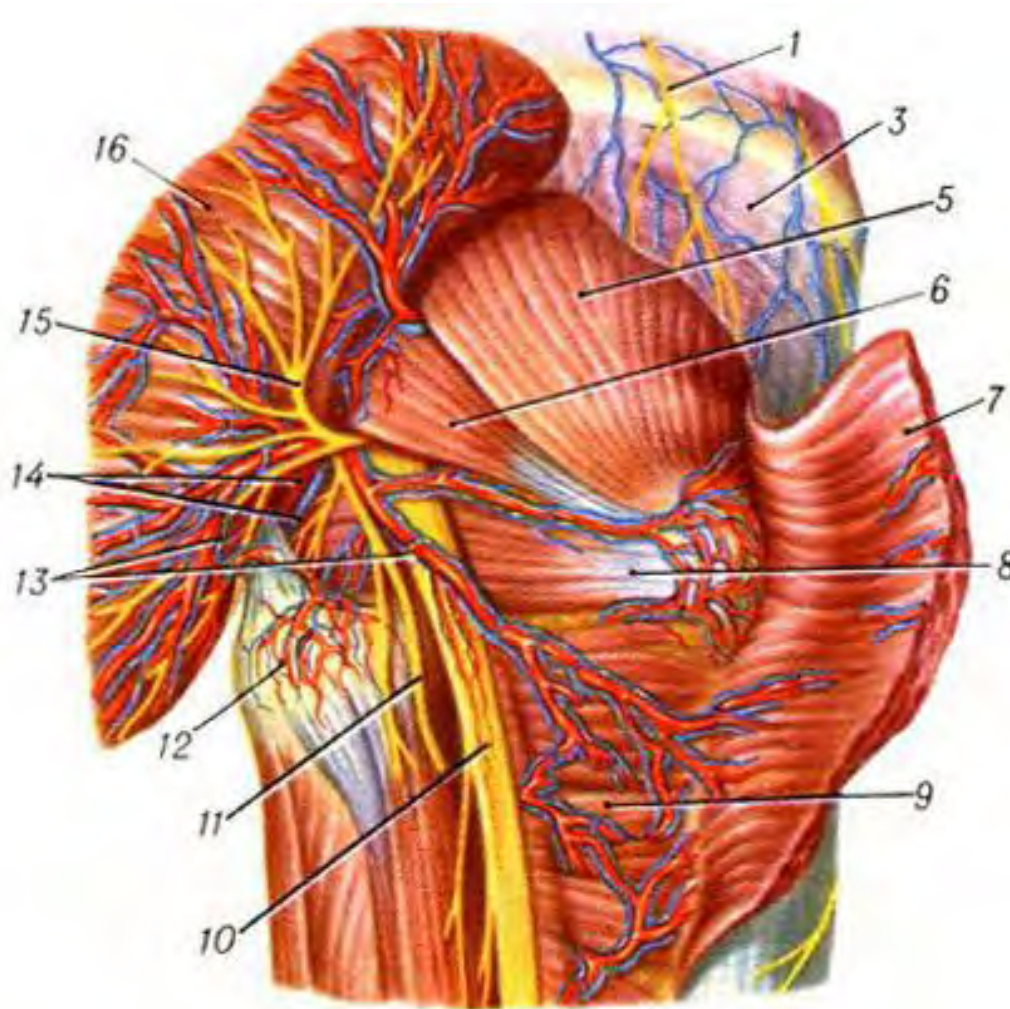

Половой нерв



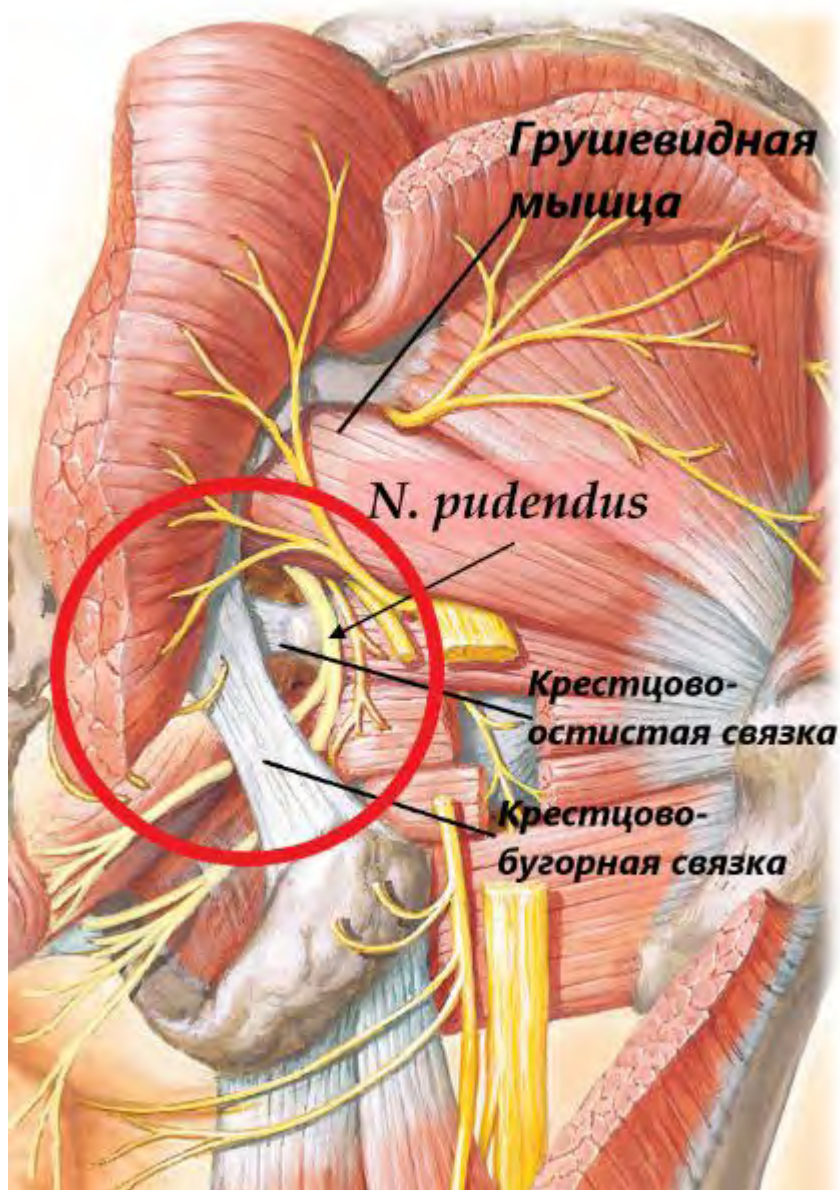

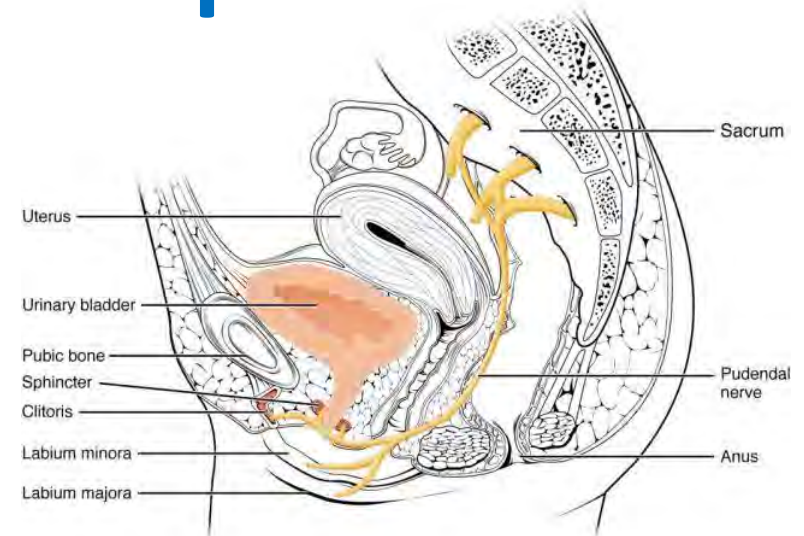

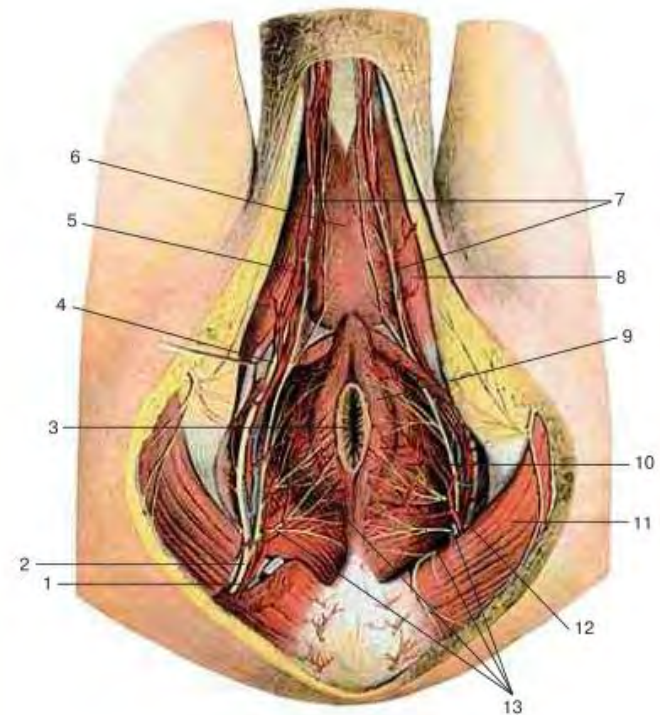

Задний кожный нерв бедра



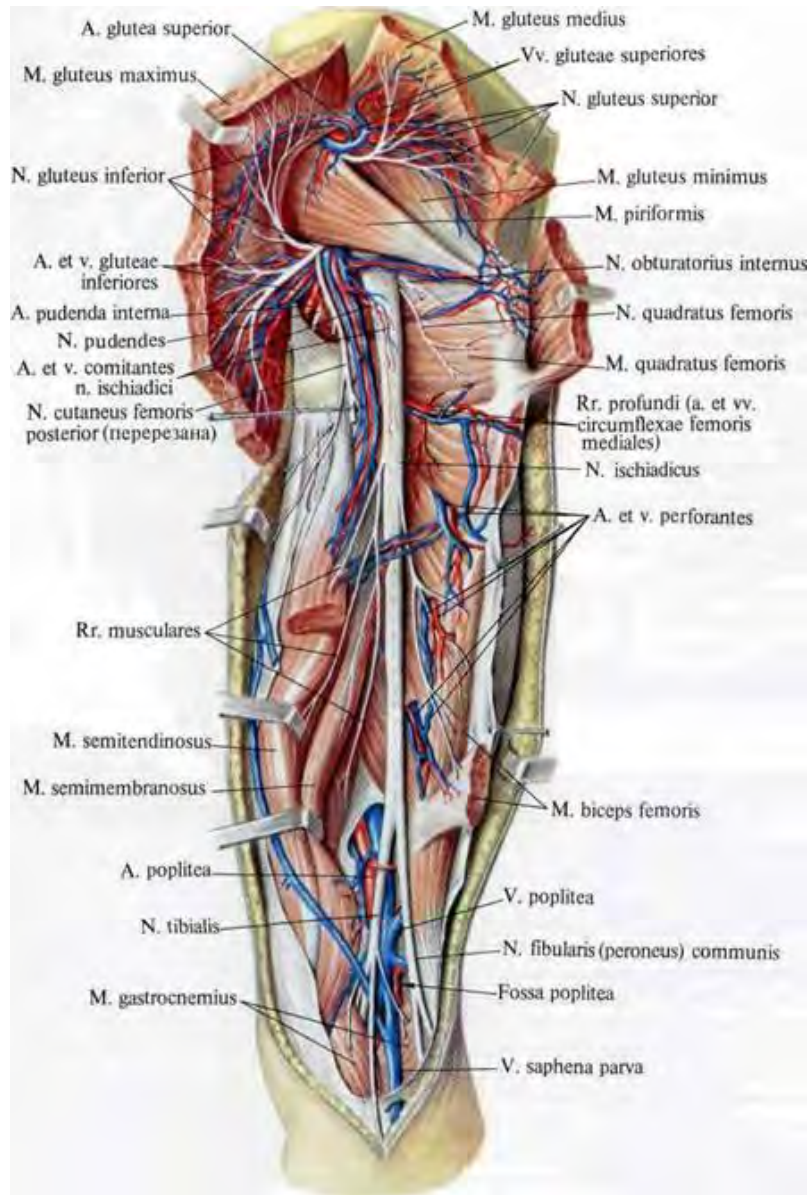

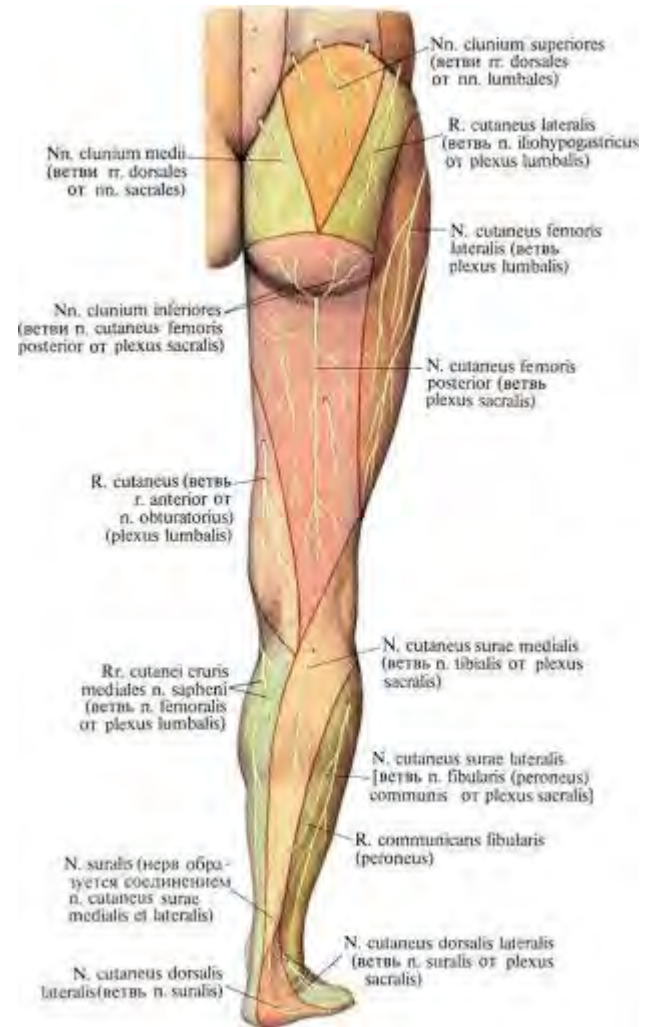

Седлищный нерв



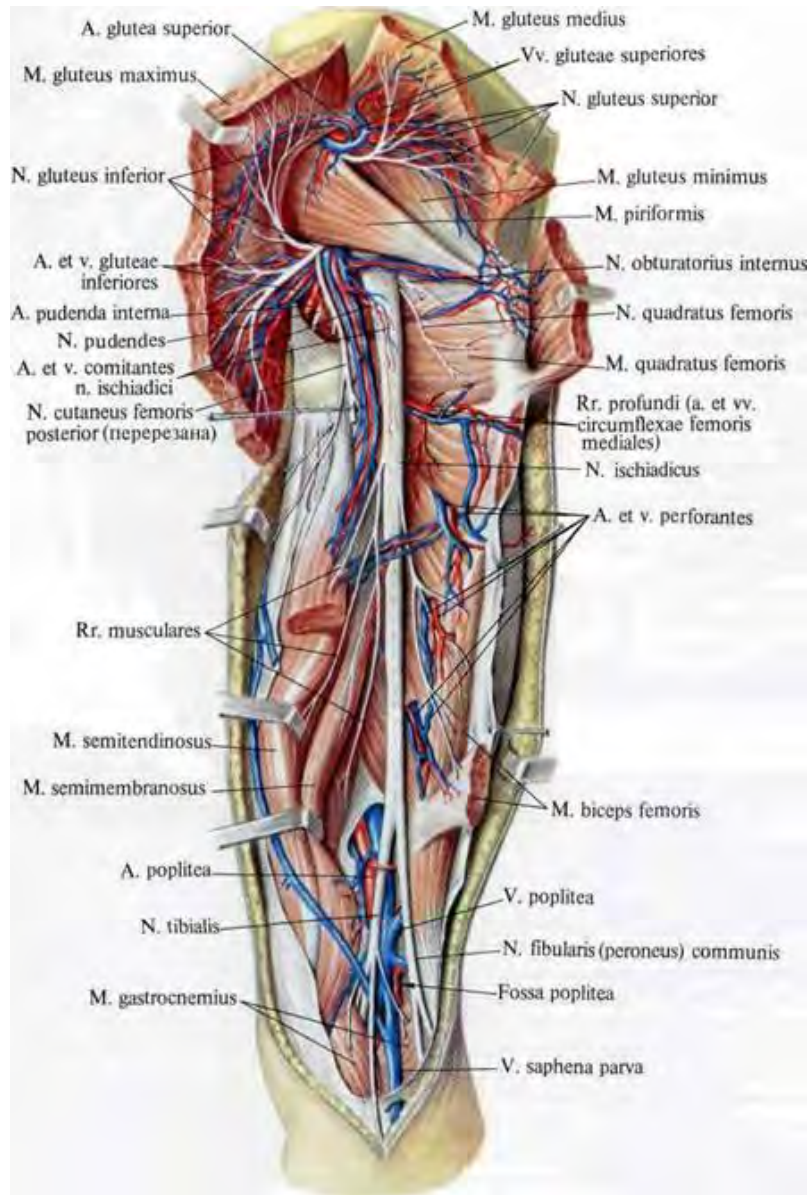

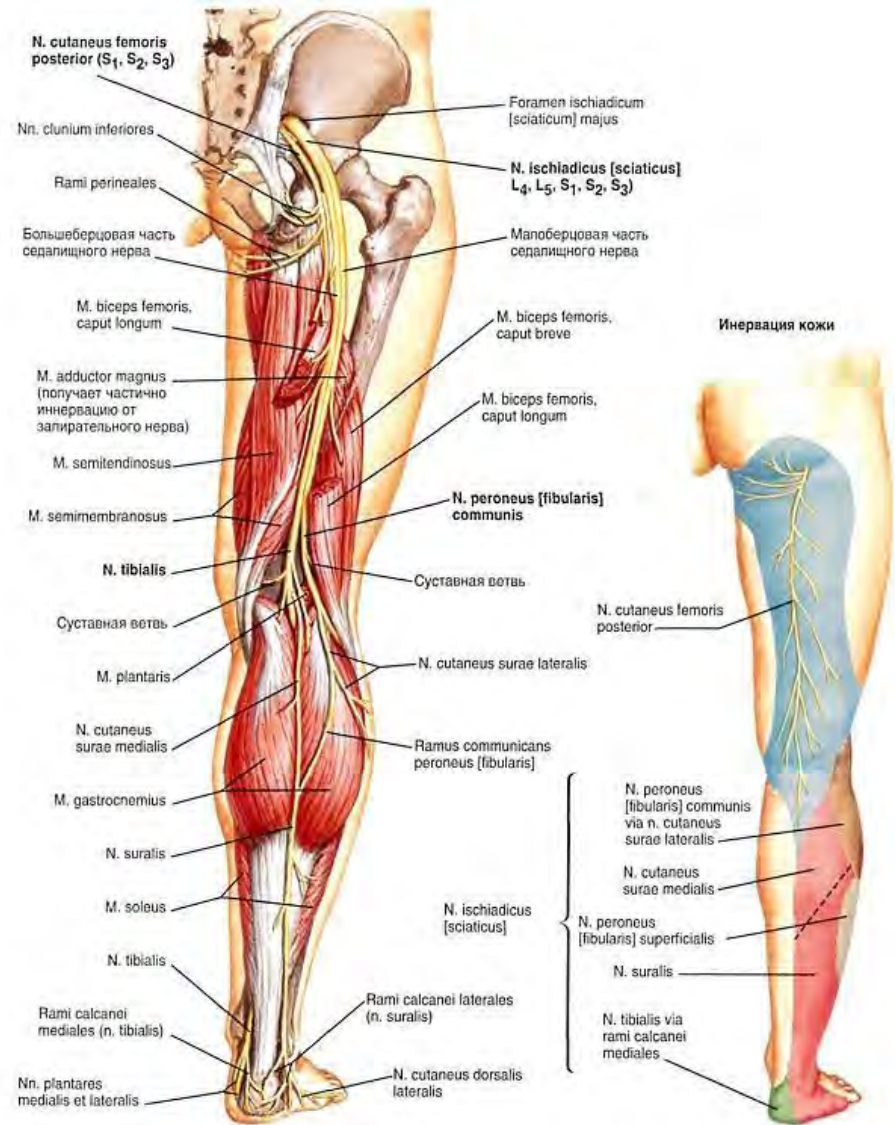

Общий малоберцовый нерв



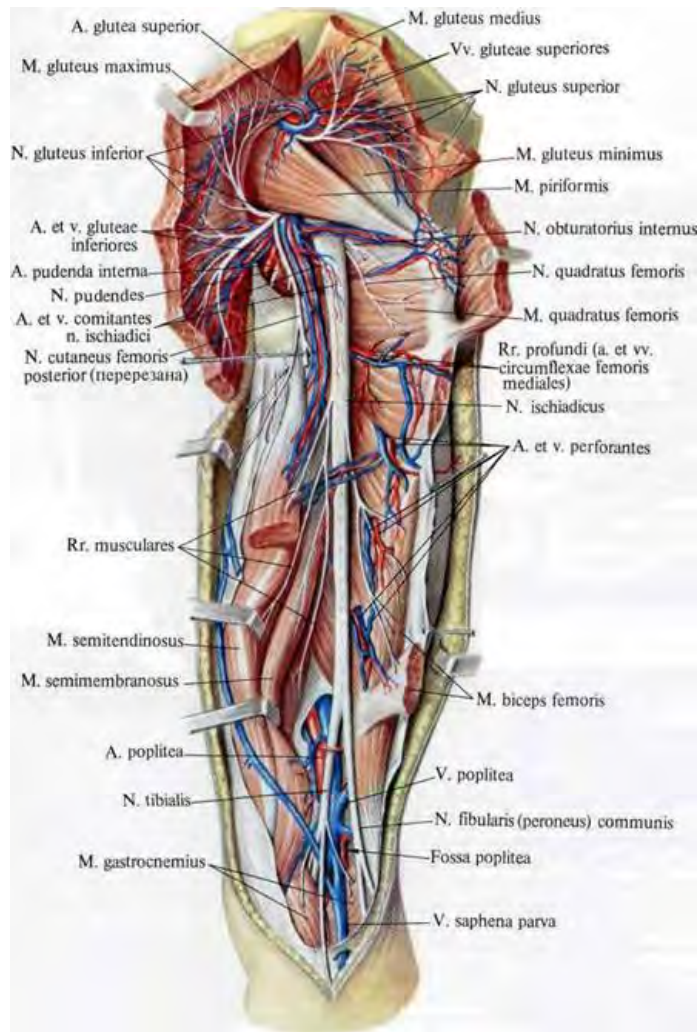

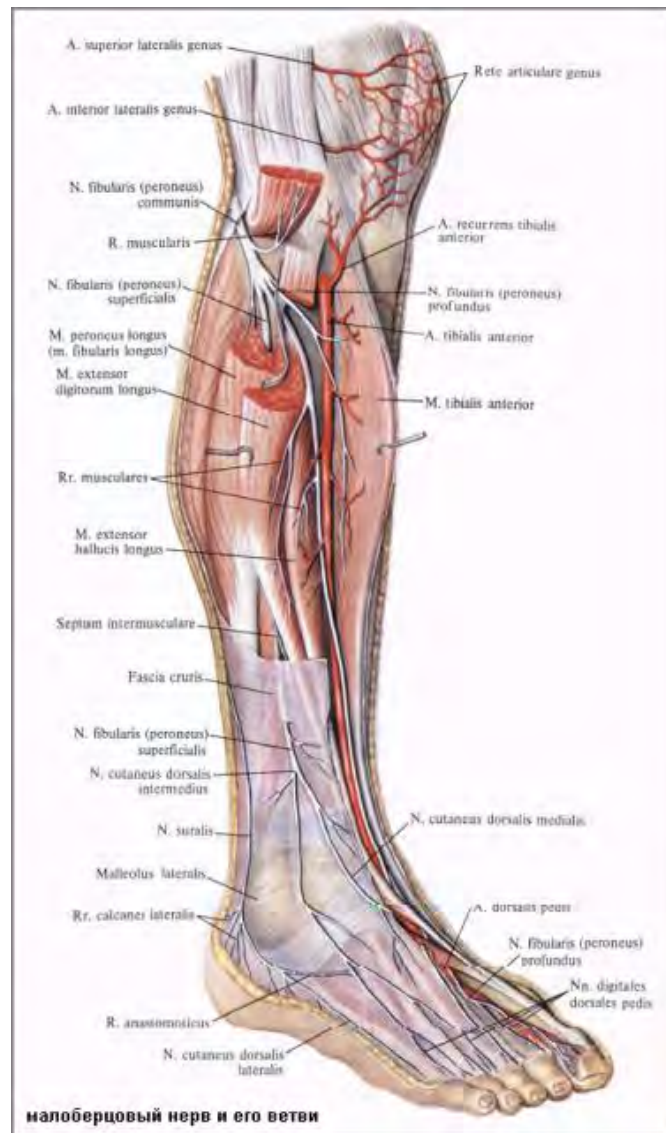

Поверхностный малоберцовый нерв



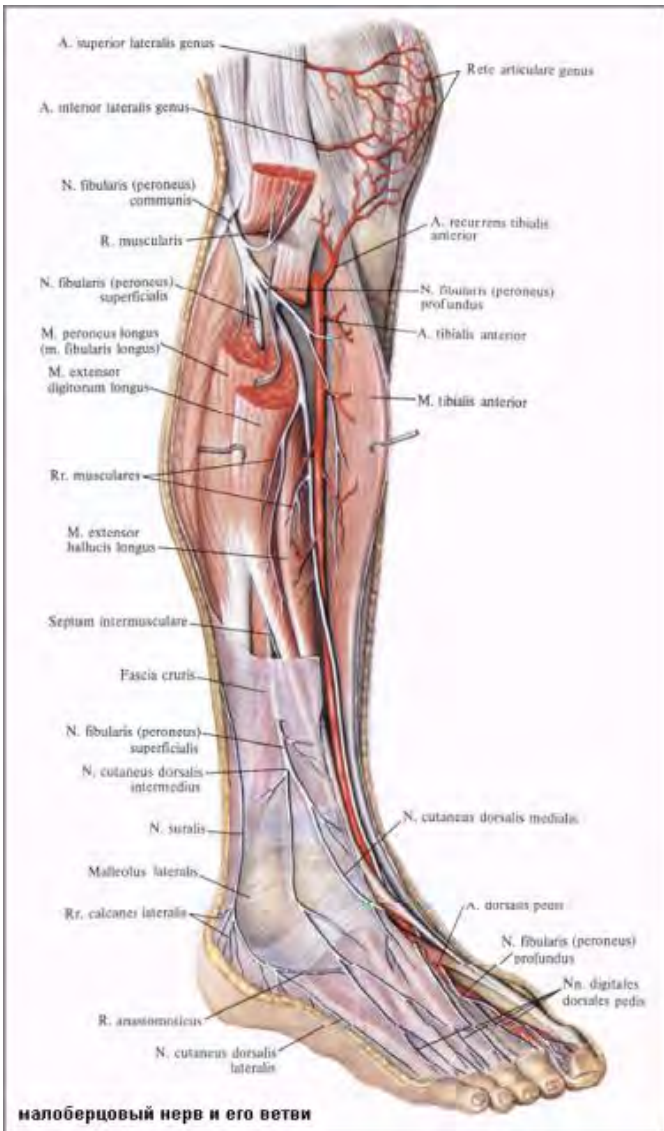

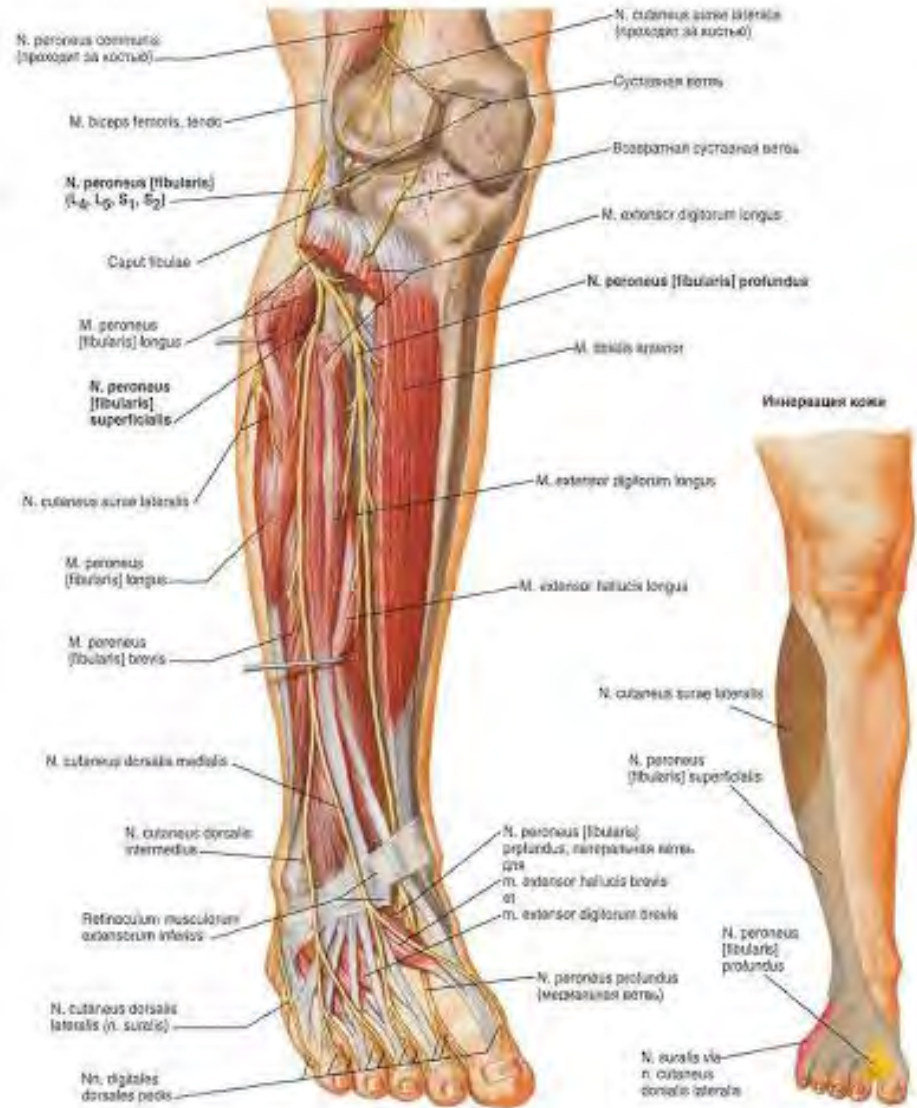

Глубокий малоберцовый нерв



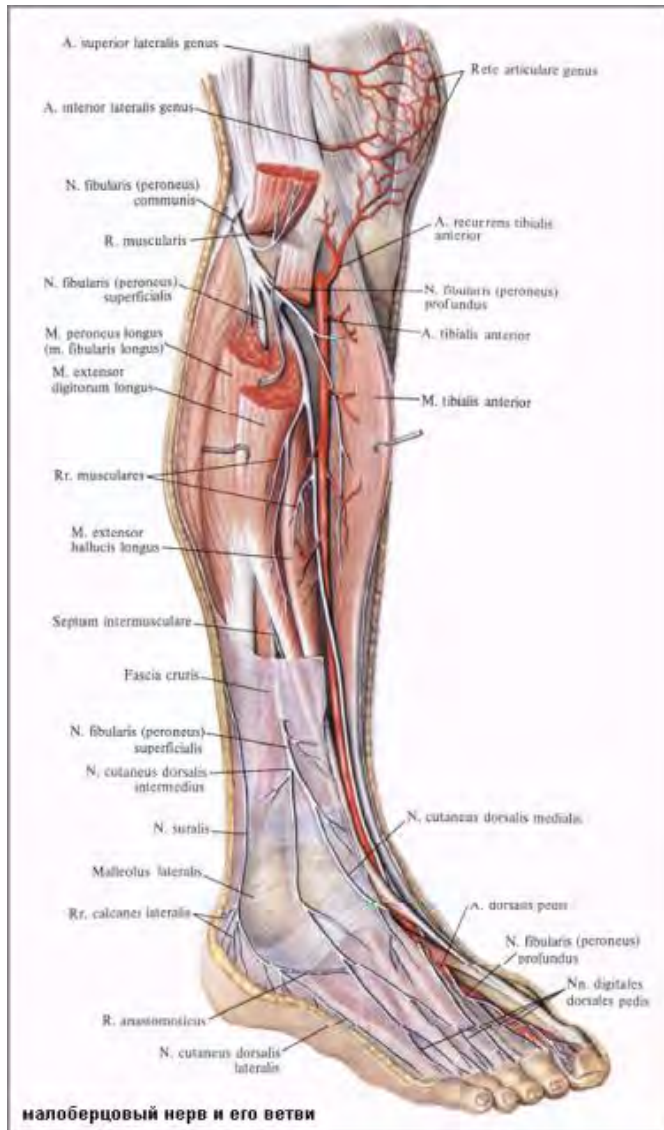

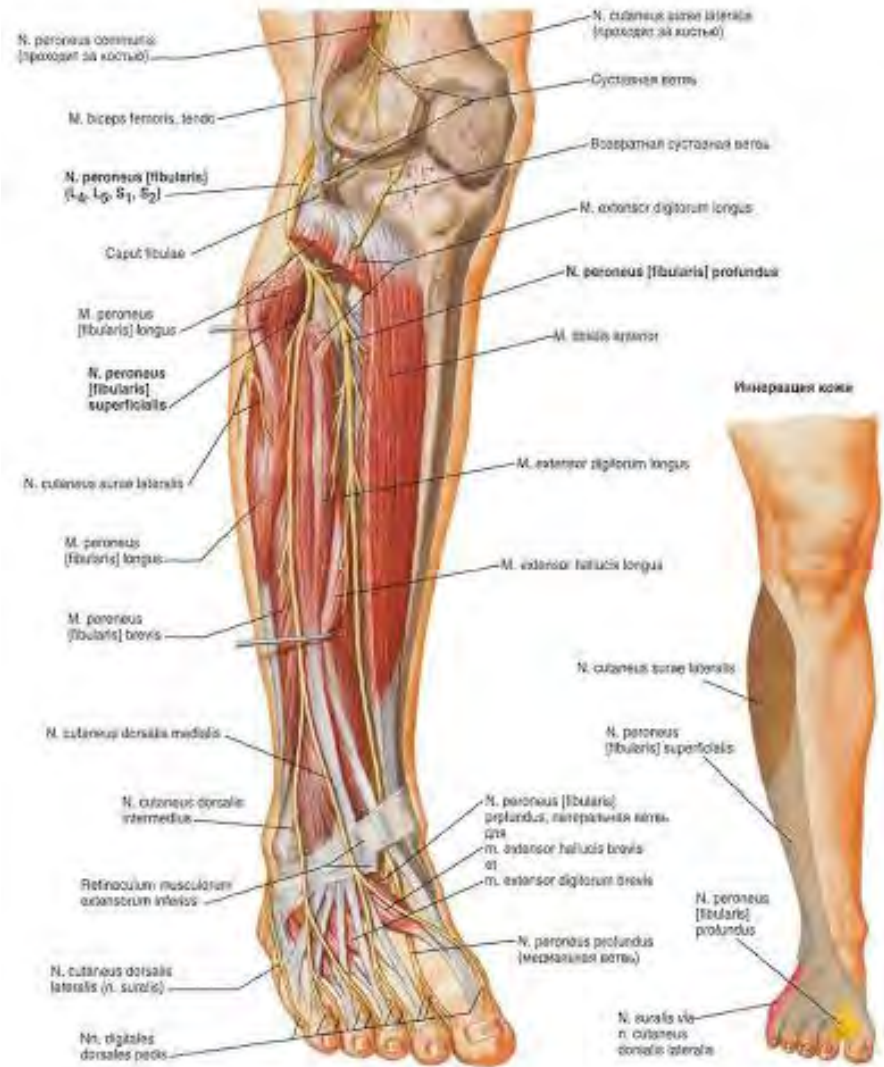

Большеберцовый нерв



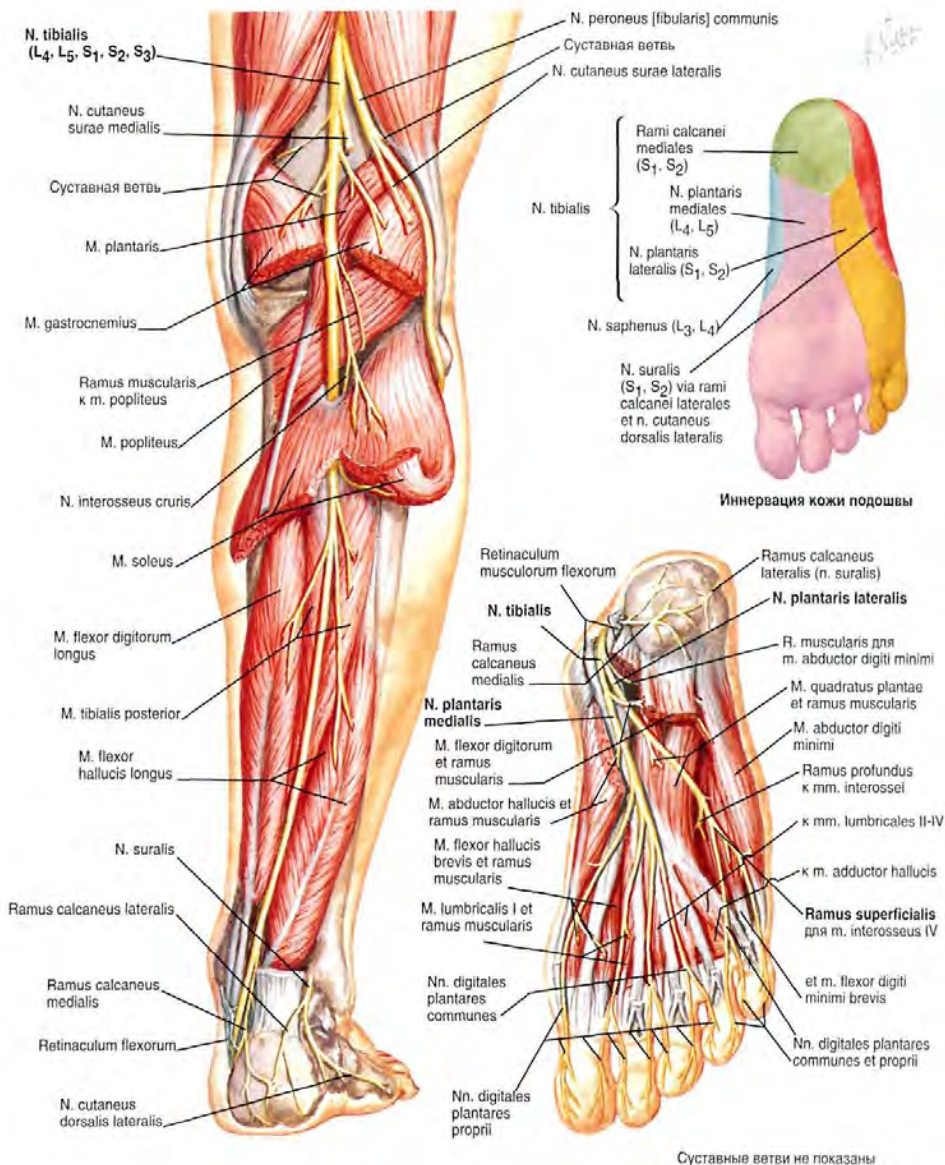

Иннервация кожи подошвы

Суставные ветви не показаны

