

ФГБОУ ВО Московский государственный университет им. М.В. Ломоносова
Факультет фундаментальной медицины
Кафедра нормальной и топографической анатомии

Мышцы шеи

доцент **Стрижков Алексей Евгеньевич**

<http://strizhkov.com>

Москва – 2021

Подзатылочные мышцы

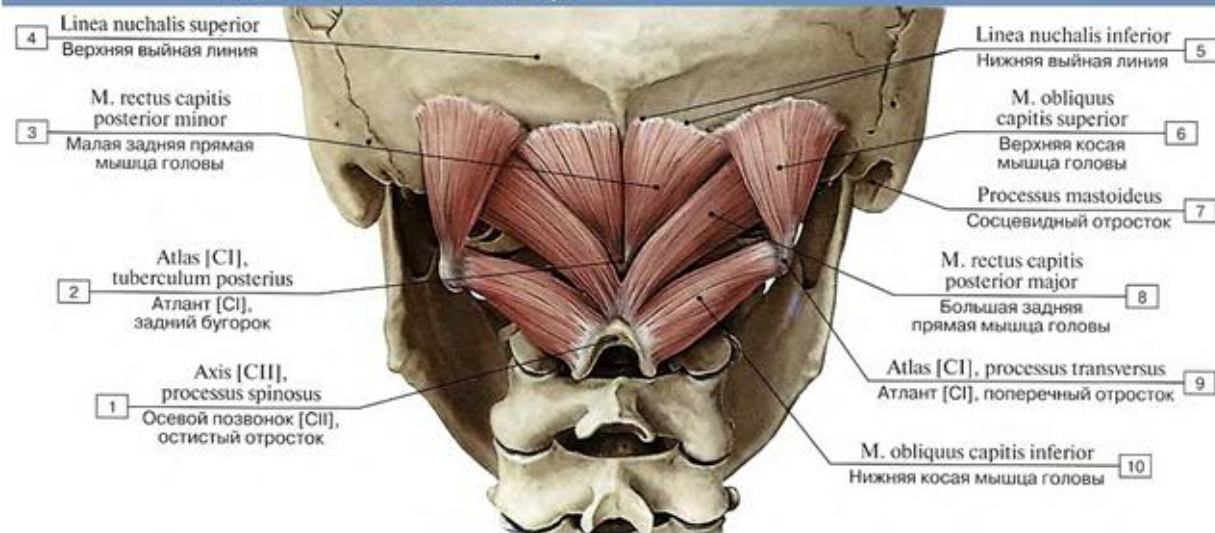

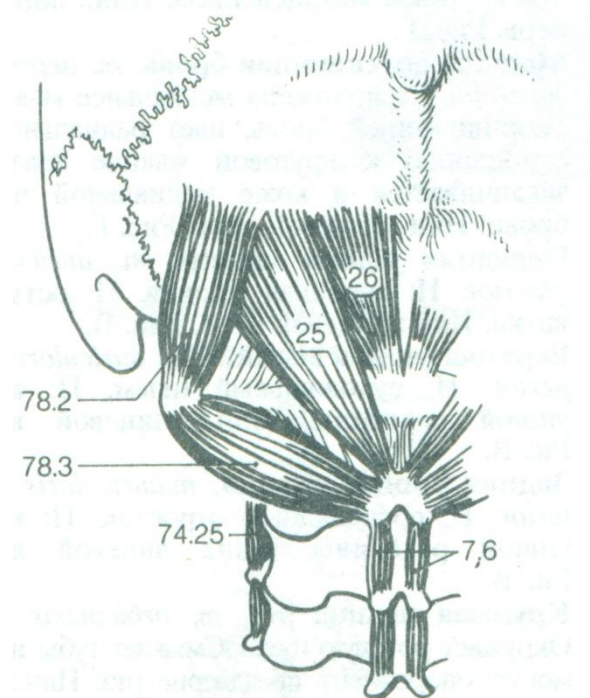

1 – Axis [CII], spinous process; 2 – Atlas [CI], posterior tubercle; 3 – Rectus capitis posterior minor; 4 – Superior nuchal line; 5 – Inferior nuchal line; 6 – Obliquus capitis superior; 7 – Mastoid process; 8 – Rectus capitis posterior major; 9 – Atlas [CI], transverse process; 10 – Obliquus capitis inferior

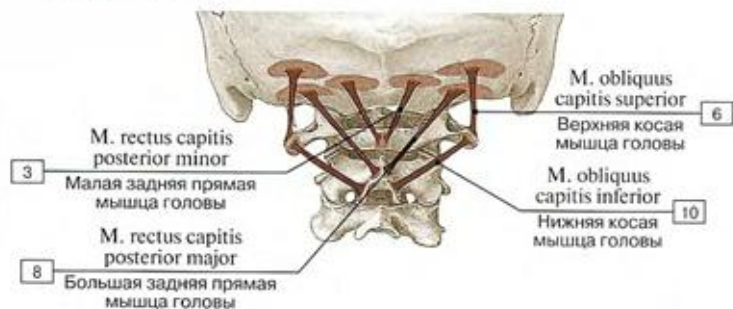

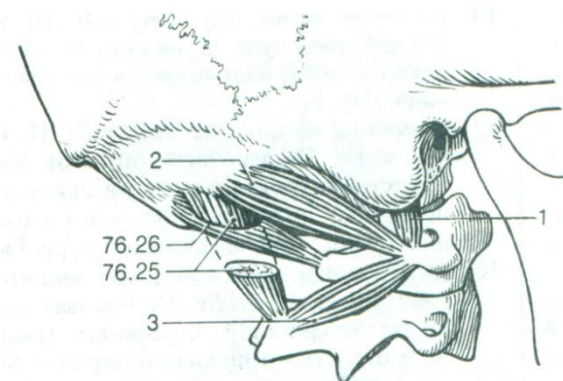

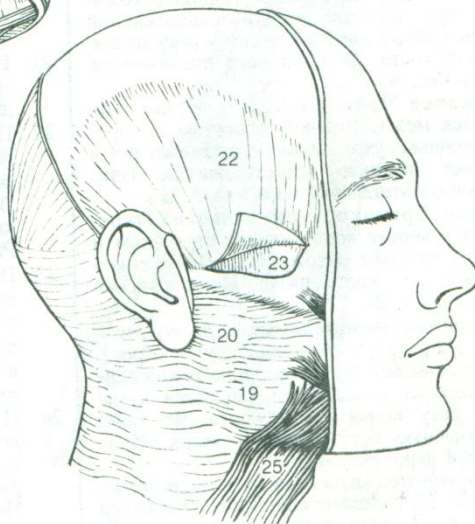

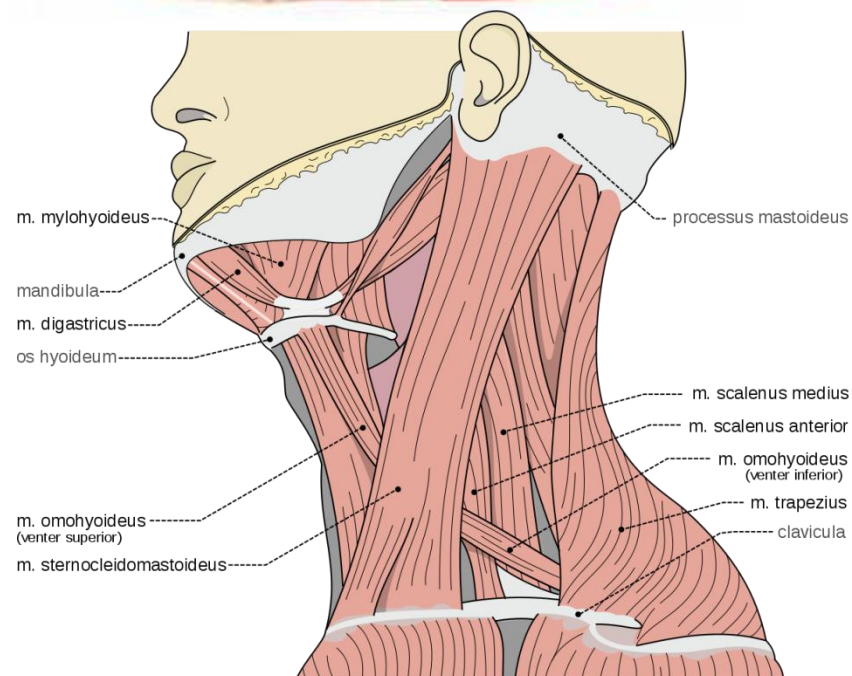

Средняя группа: мышцы подъязычной кости



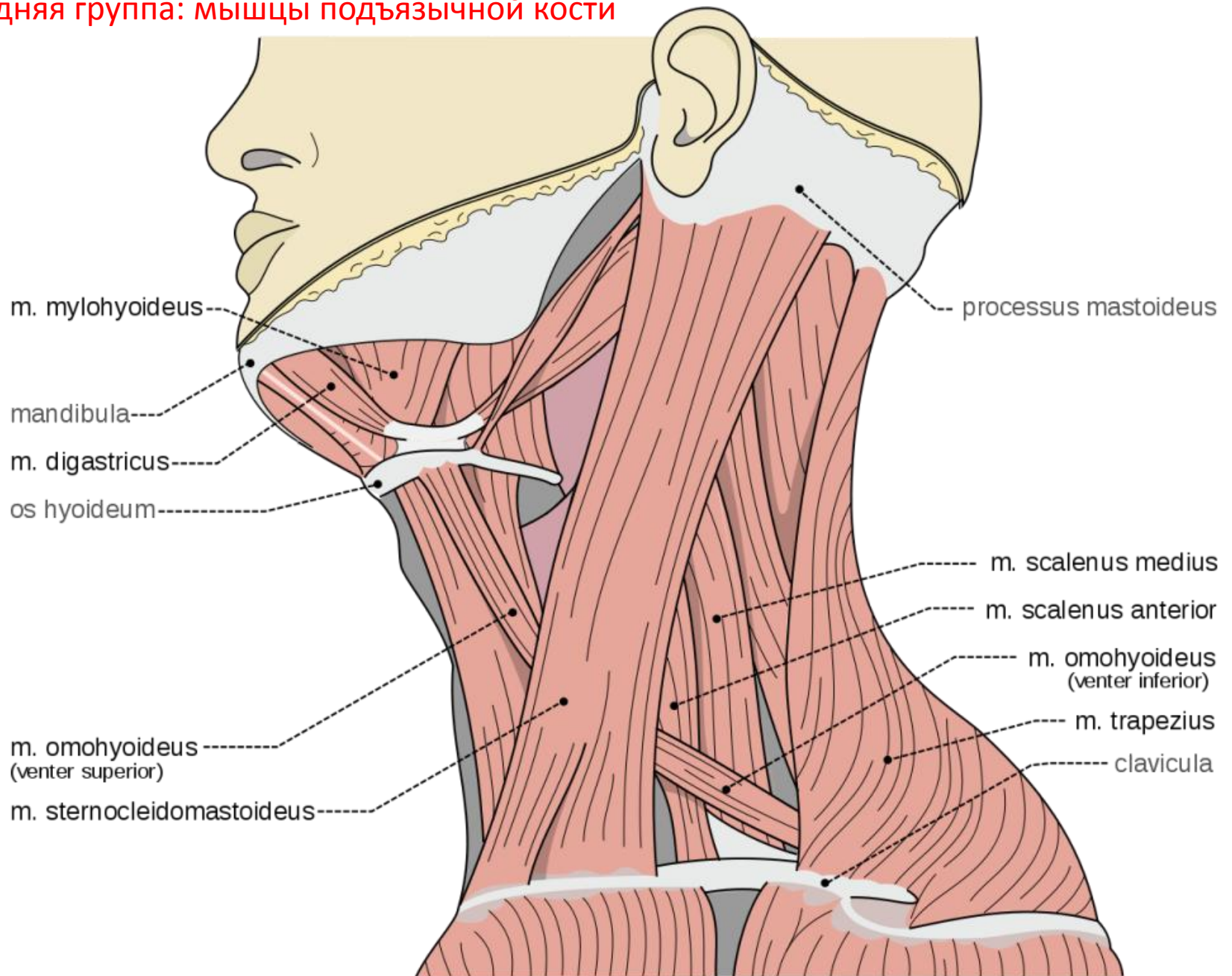

Надподъязычные мышцы, вид спереди и снизу



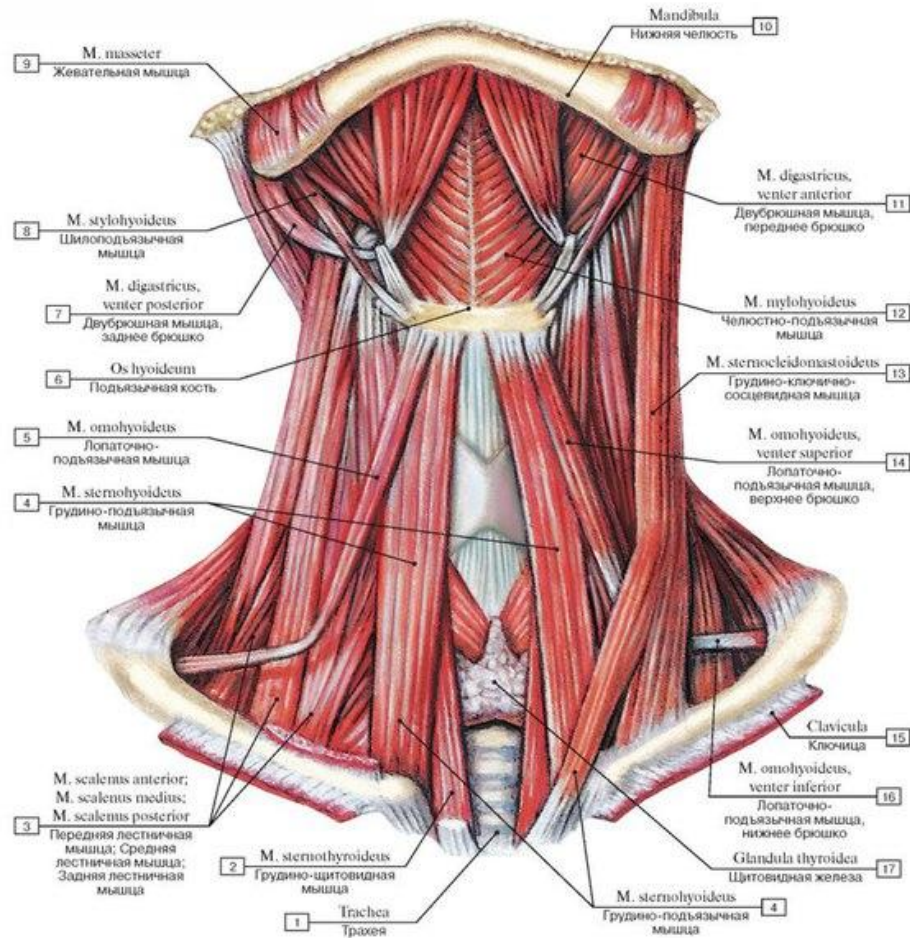

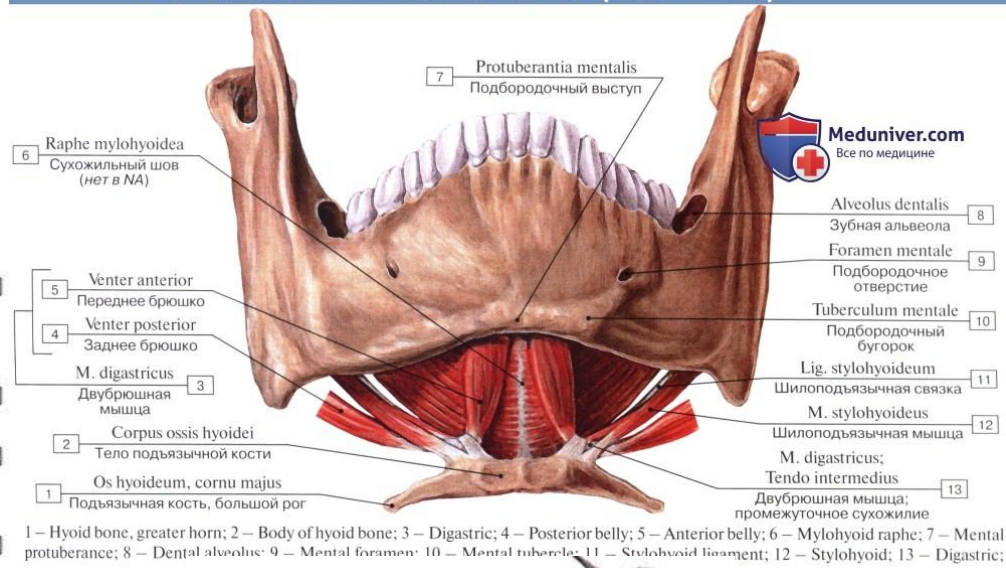

1 – Hyoid bone, greater horn; 2 – Body of hyoid bone; 3 – Digastric; 4 – Posterior belly; 5 – Anterior belly; 6 – Mylohyoid raphe; 7 – Mental protuberance; 8 – Dental alveolus; 9 – Mental foramen; 10 – Mental tubercle; 11 – Stylohyoid ligament; 12 – Stylohyoid; 13 – Digastric;



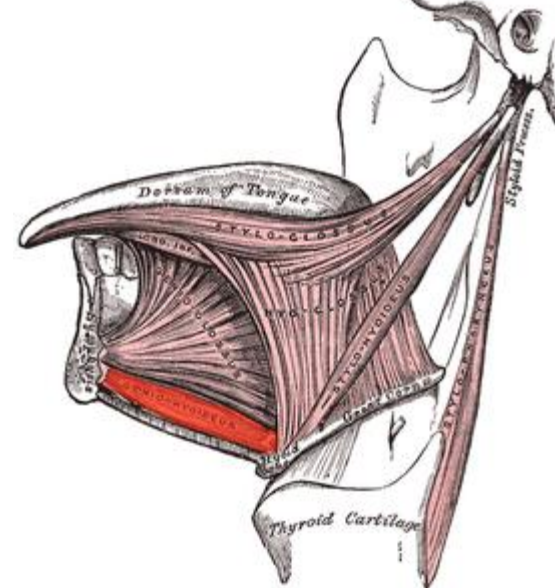

Подподъязычные мышцы



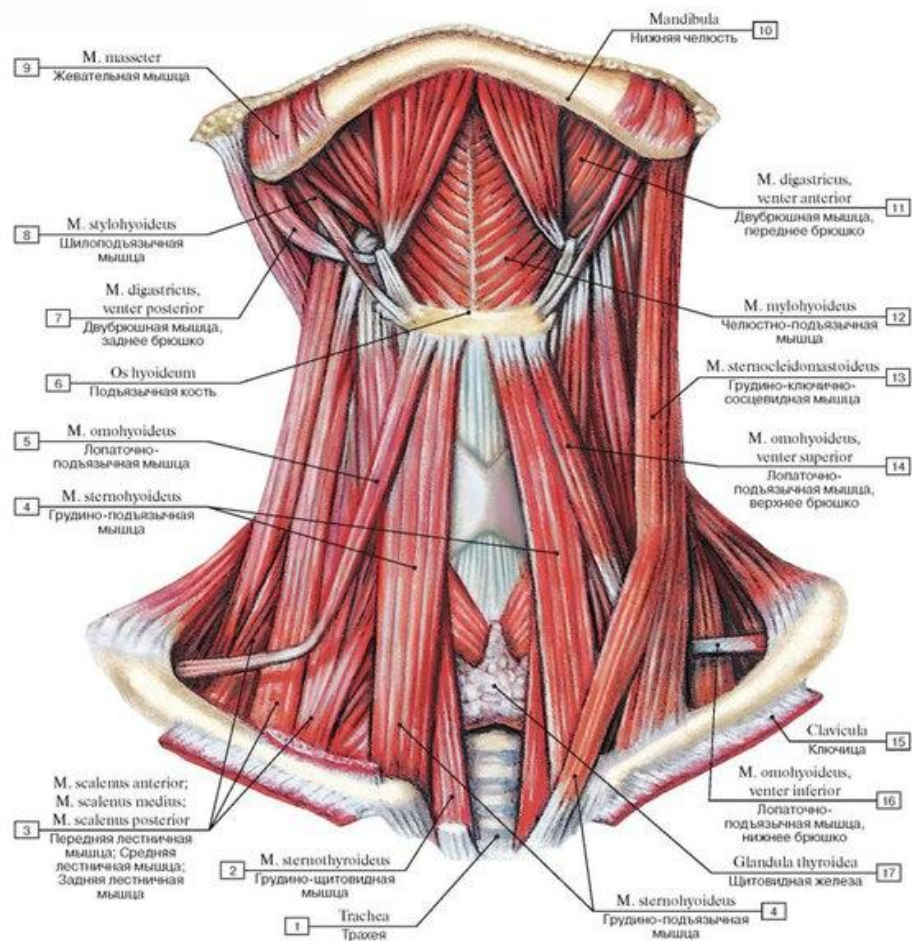

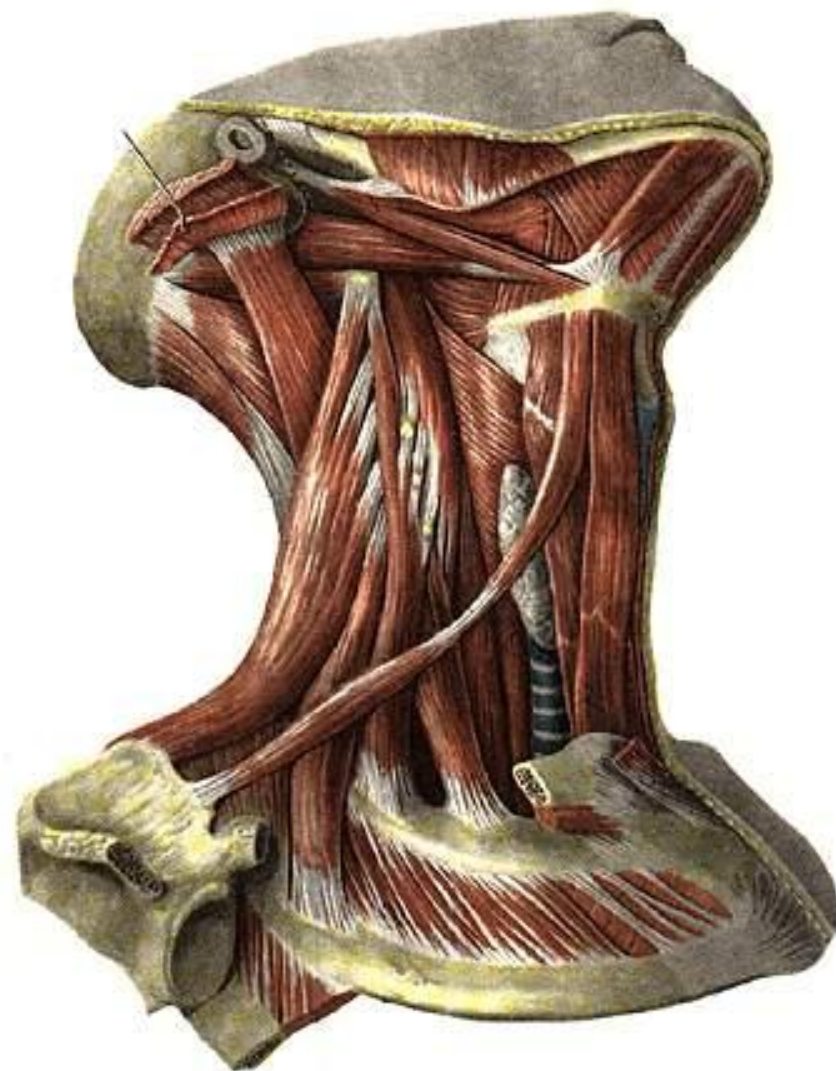

Глубокие мышцы шеи



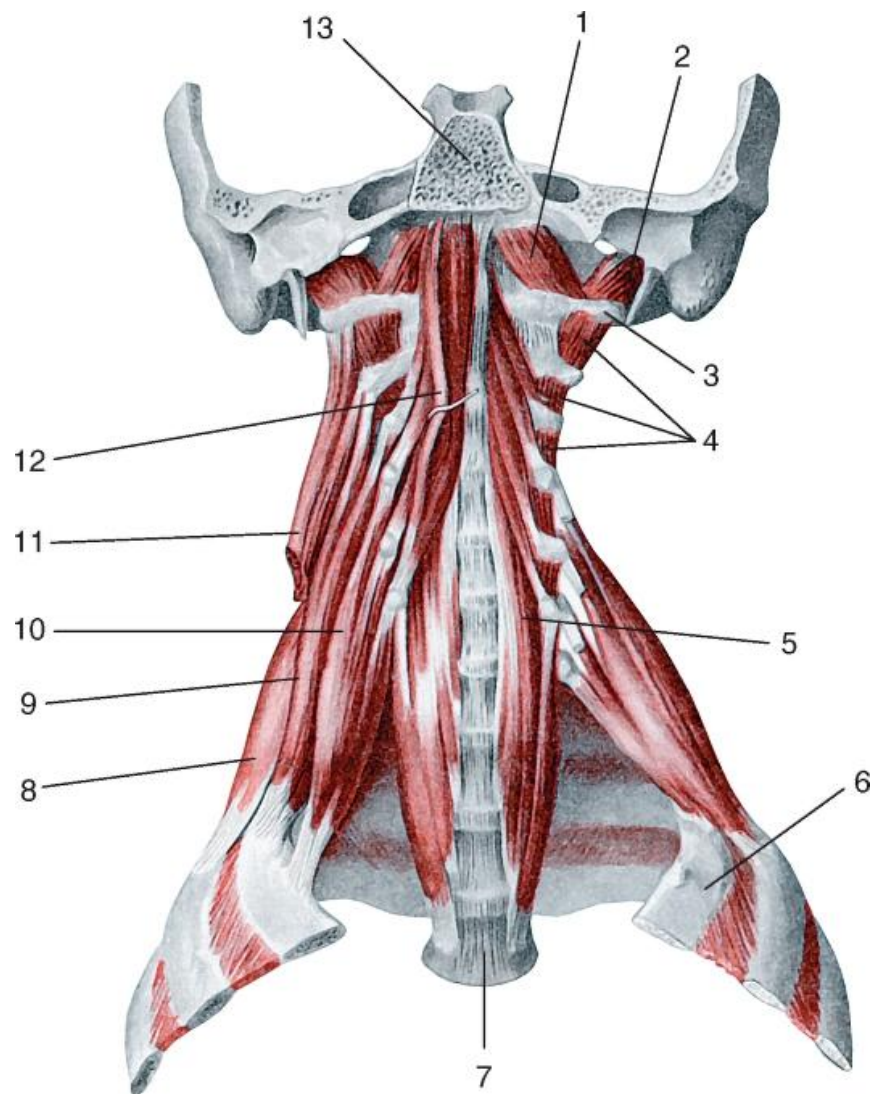

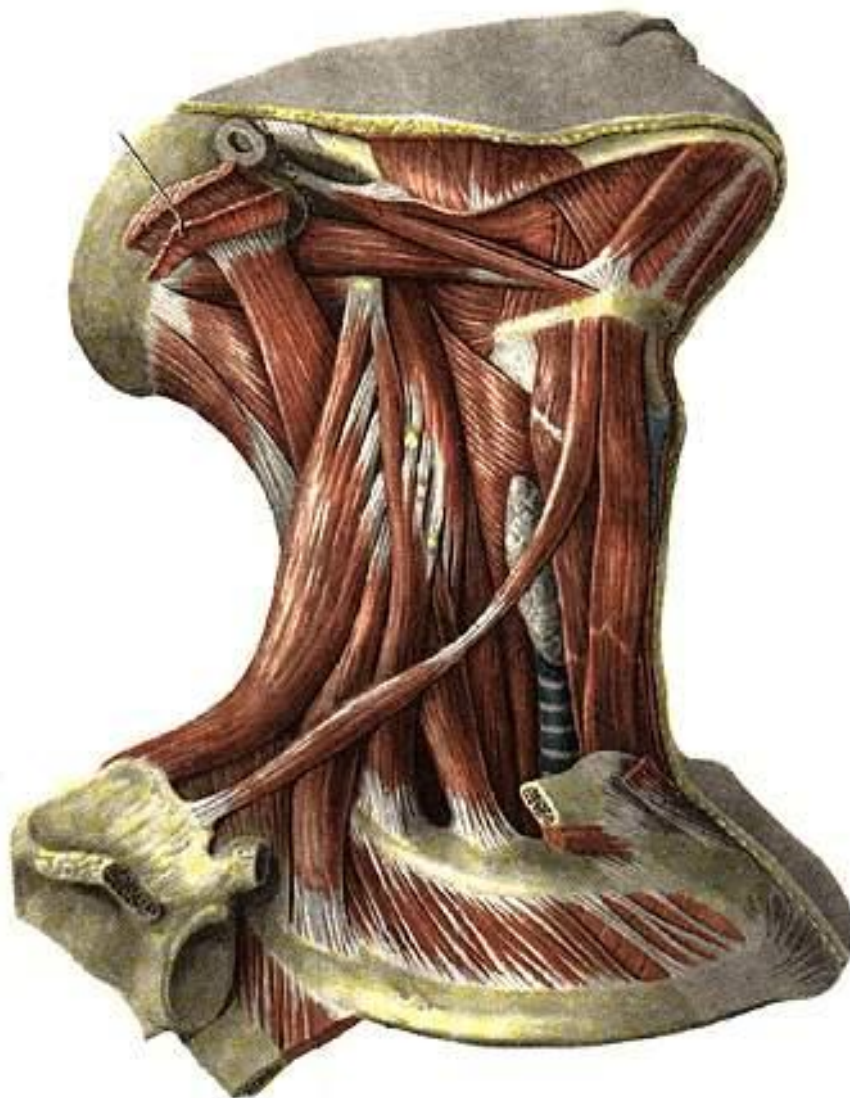

Глубокие мышцы шеи



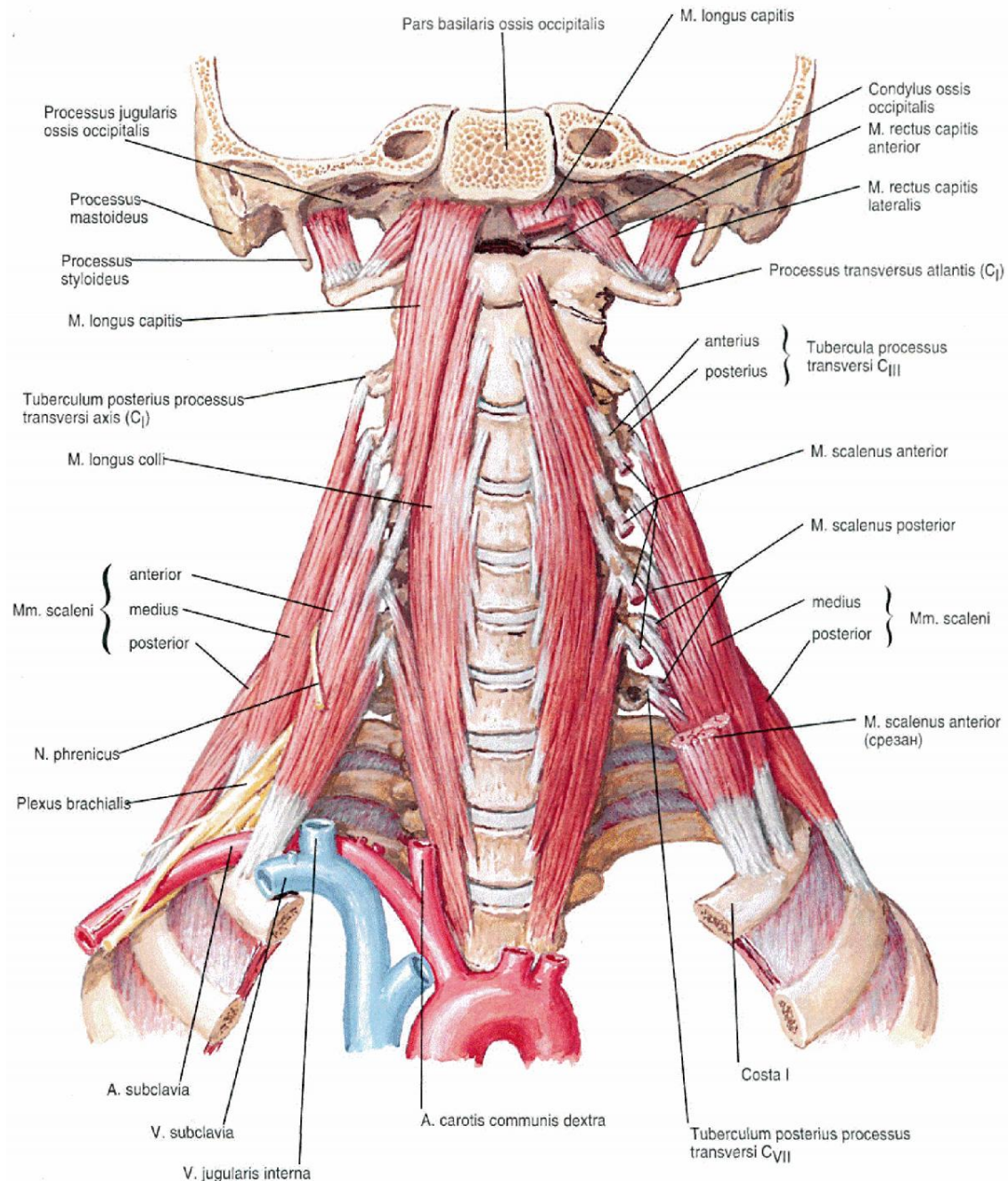

Области и треугольники головы и шеи



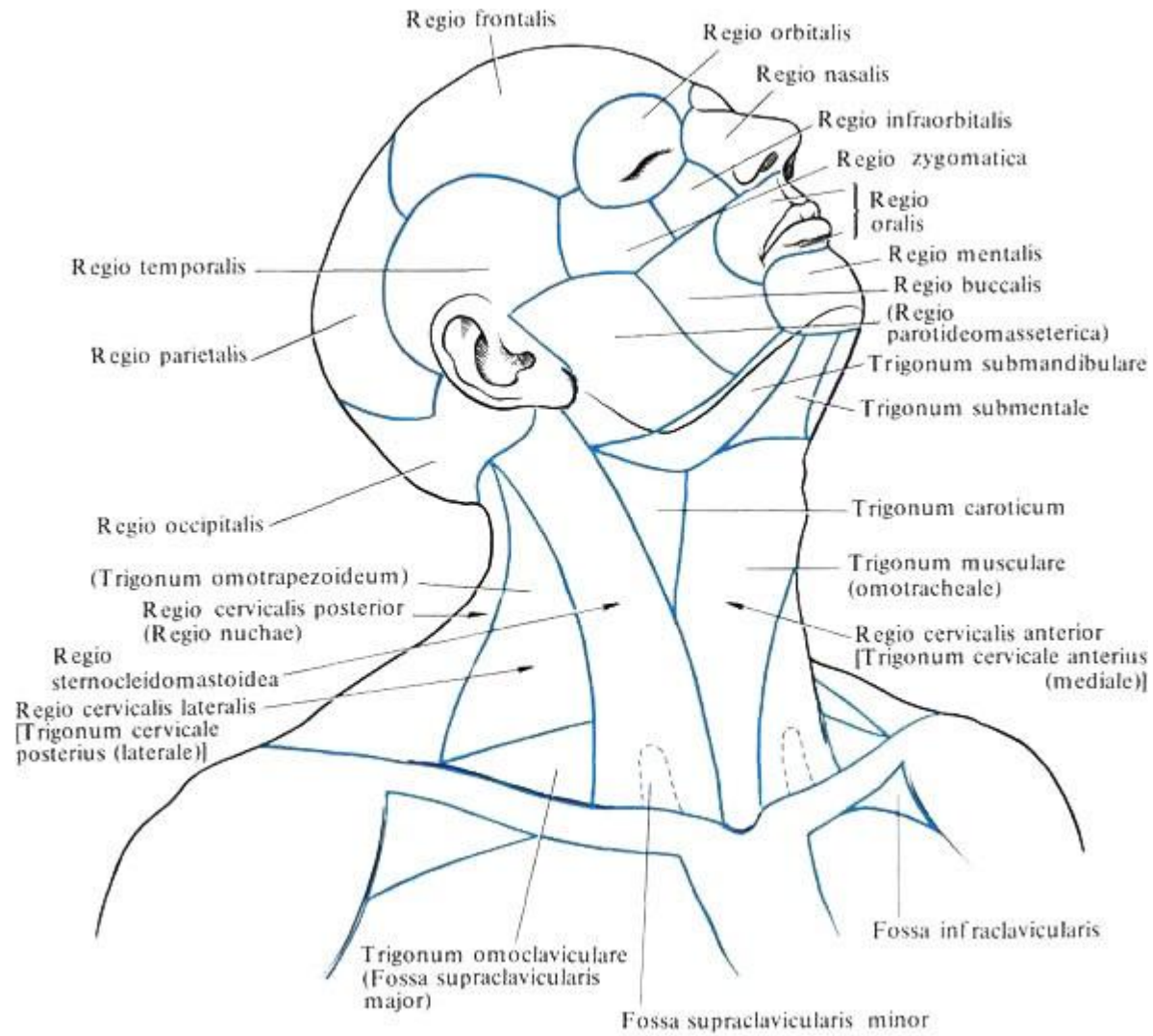

Области и треугольники шеи



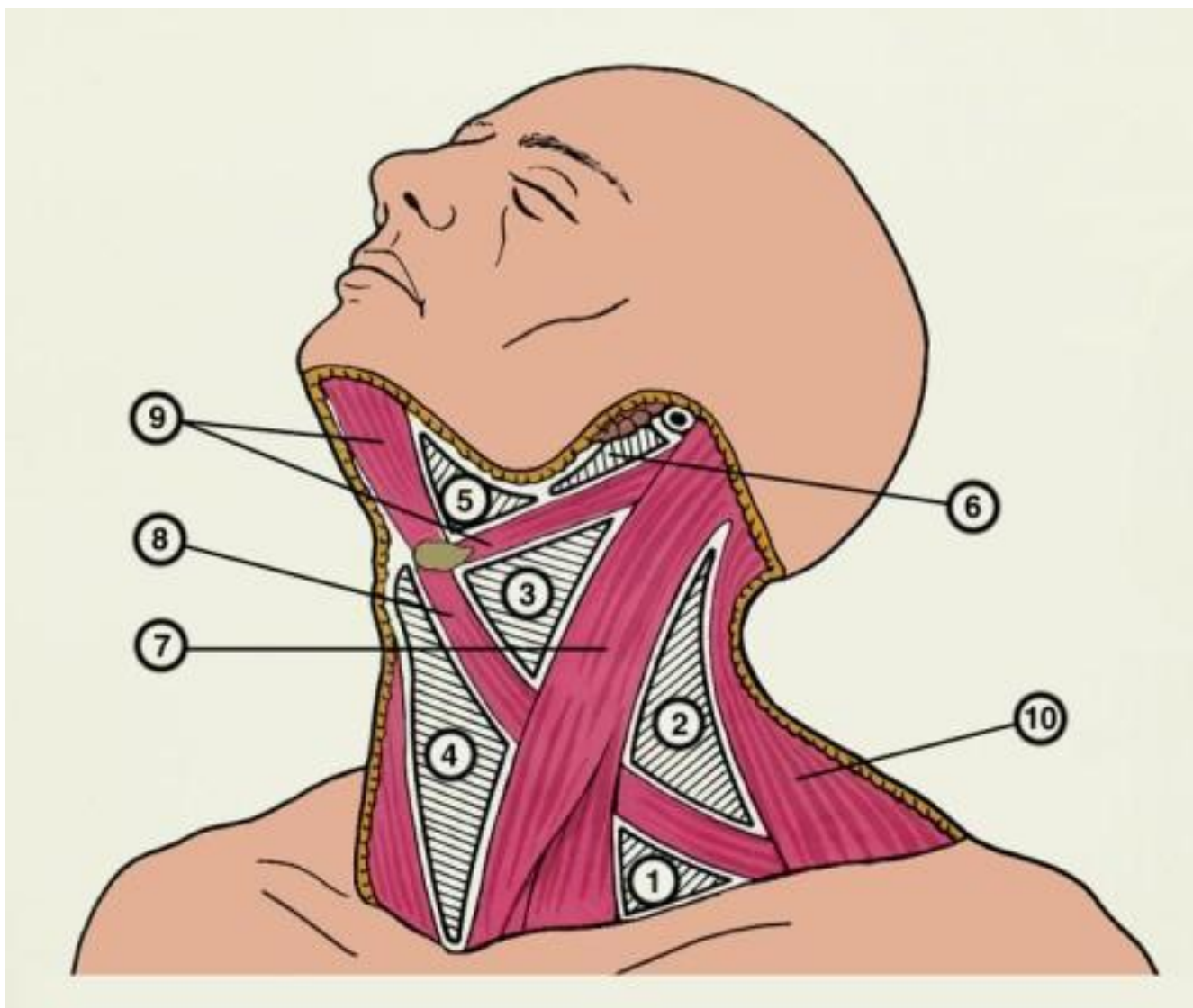

Фасции шеи (по В.Н. Шевкуненко)



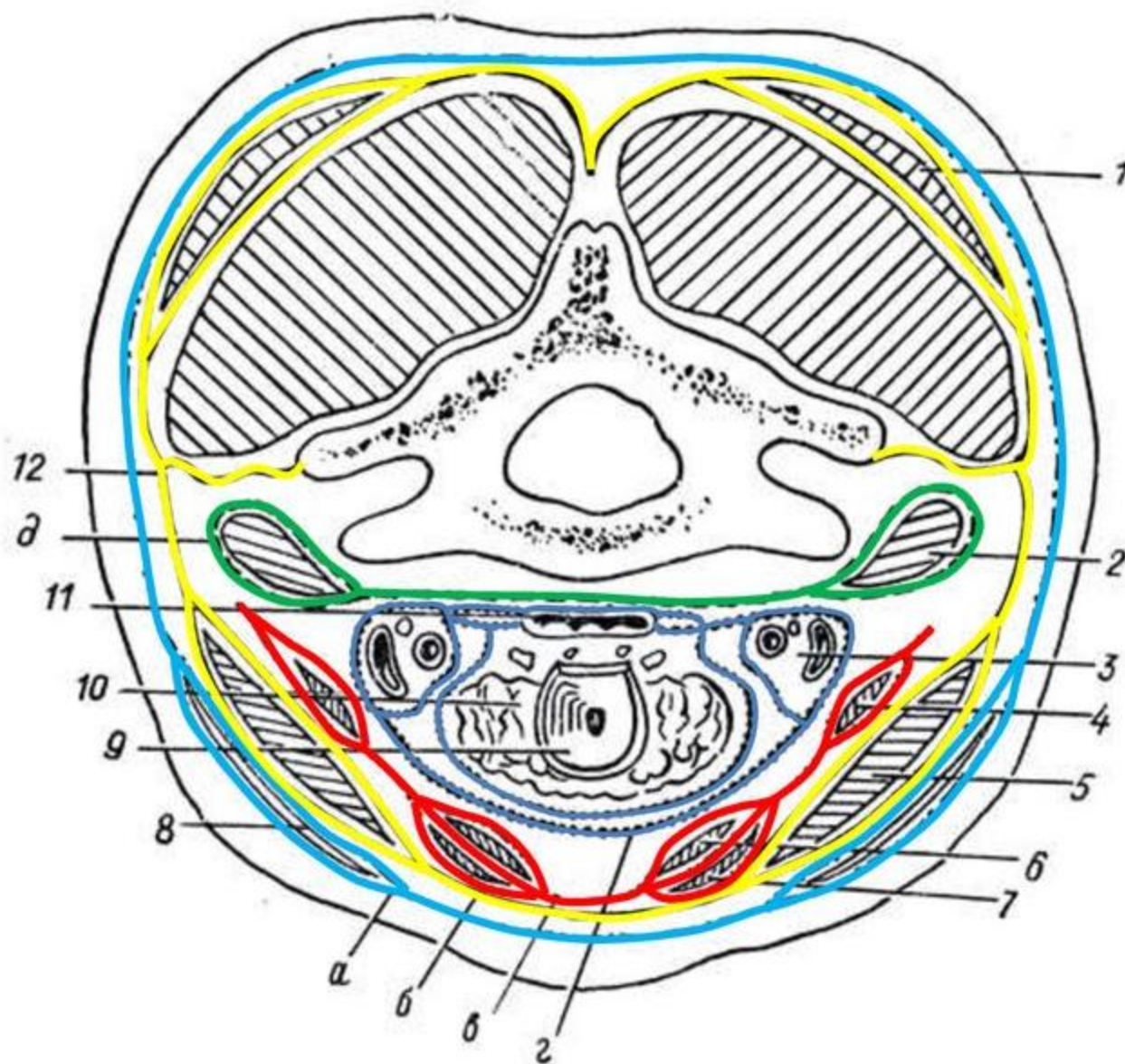

Фасции шеи (по В.Н. Шевкуненко
и международной анатомической номенклатуре)

Fascia colli superficialis

**Lamina superficialis
fasciae colli propriae**

**Lamina profunda fasciae
colli propriae**

Fascia endocervicalis

Fascia prevertebralis



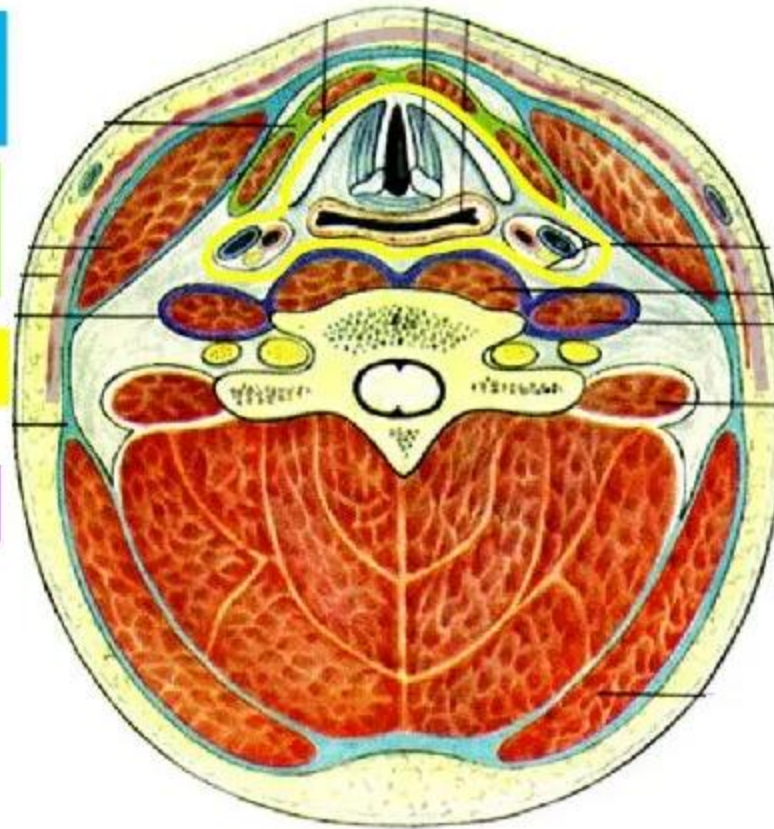

lamina superficialis

lamina pretrachealis

lamina prevertebralis

Спасибо за внимание!